

Patient Name	Mrs. RAJNI KATARIA	Ref. Doctor Name	Life Care Path Lab, Tauru	Specimen Received	22/05/2019
Age/Sex	33 Years/Female	Client Code	MolQ1518P	Specimen Type	Tissue
Patient ID	011905220177	Ref. Doctor		Collection	22/05/2019
Specimen ID	MOLQ/B-932/19			Report Date	25/05/2019

SURGICAL PATHOLOGY REPORT

Ovary

DIAGNOSIS

Chocolate cyst

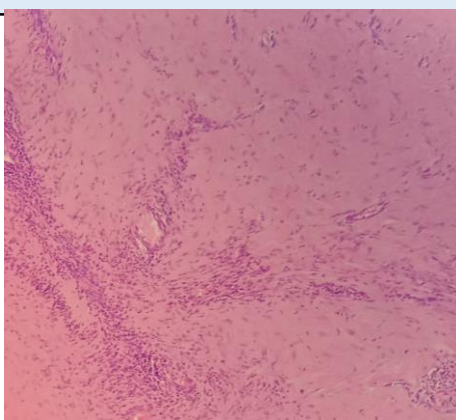

SPECIMEN

Ovary

GROSS

Received 8x7.5cm greyish white tissue piece.

Microscopy

Section examined shows ovarian tissue with hemosiderin laden macrophages blood vessels few calcified areas mature adipose cells.

Note : All biopsy specimen will be stored for 15 (fifteen)days, block and slides for 5(five) years only from the time of receipt at the laboratory. No request ,for any of the above ,will be entertained after the due date.

Reference

- i) Rosai and Ackerman's Surgical Pathology.
- ii) Modern Surgical Pathology.

A handwritten signature in black ink, appearing to read 'Gulshan', written over a light blue rectangular background.

Gulshan Yadav, MD
Consultant Pathologist