

Patient Name	Mrs. ASHA	Client Name	Vedic Hospital	Specimen Received	22/05/2019
Age/Sex	25 Years/Female	Client Code	MolQ1492CM	Specimen Type	Tissue
Patient ID	011905220057	Ref. Doctor		Collection	22/05/2019
Specimen ID	MOLQ/B-928/19			Report Date	25/05/2019

SURGICAL PATHOLOGY REPORT

Left breast lump

DIAGNOSIS

Benign breast lesion.

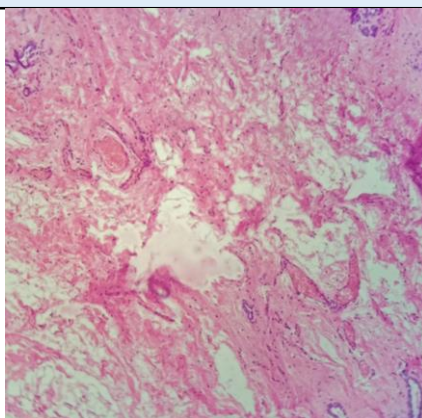

SPECIMEN

Left breast lump

GROSS

Receive 3x3cm yellowish tissue piece.

Microscopy

Section examined shows cystically dilated ducts with cuboidal epithelium with small round nucleus surrounded by fibro collagenous tissue. No granuloma seen. No malignant cells seen.

Note : All biopsy specimen will be stored for 15 (fifteen)days, block and slides for 5(five) years only from the time of receipt at the laboratory. No request ,for any of the above ,will be entertained after the due date.

Reference

- i) Rosai and Ackerman's Surgical Pathology.
- ii) Modern Surgical Pathology.

Gulshan Yadav, MD
Consultant Pathologist