

Patient Name	Mrs. RITU HARJAI	Client Name	Lifeaid Wellness Centre)	Specimen Received	17/05/19
Age/Sex	43 Years/Female	Client Code	MolQ1476CM	Specimen Type	Tissue
Patient ID	011905180315	Ref. Doctor		Collection Date	17/05/19
Specimen ID	MOLQ/B-900/19			Report Date	24/05/19

SURGICAL PATHOLOGY REPORT

Upper GI endoscopy

DIAGNOSIS

Non Specific Inflammation

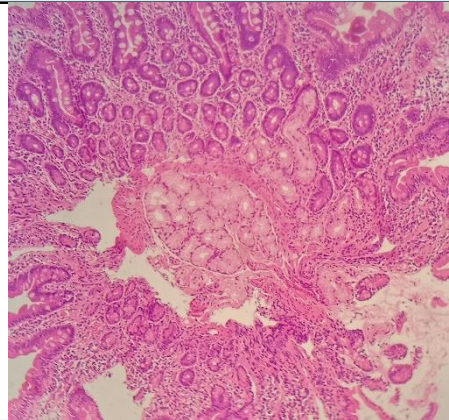

SPECIMEN

Upper GI endoscopy

GROSS

Received multiple greyish white tissue piece.

Microscopy

Section examined shows villi having columnar lining epithelium with small round nucleus, submucosal glands and mononuclear inflammatory cells.

No granuloma and no malignant cells seen.

Note : All biopsy specimen will be stored for 15 (fifteen)days, block and slides for 5(five) years only from the time of receipt at the laboratory. No request ,for any of the above ,will be entertained after the due date.

Reference

- i) Rosai and Ackerman's Surgical Pathology.
- ii) Modern Surgical Pathology.

Gulshan Yadav, MD
Consultant Pathologist