

<b>Patient Name</b>	<b>Mr. ABHISHEK 31012</b>	<b>Client Name</b>	Pushpanjali Hospital (Revised)	<b>Specimen Received</b>	17/05/19
<b>Age/Sex</b>	23 Years/Male	<b>Client Code</b>	MolQ1789CM	<b>Specimen Type</b>	Tissue
<b>Patient ID</b>	011905170310	<b>Ref. Doctor</b>	DR.KULDEEP	<b>Collection Date</b>	17/05/19
<b>Specimen ID</b>	MOLQ/B-897/19			<b>Report Date</b>	24/05/19

## SURGICAL PATHOLOGY REPORT

### Varicose veins.

#### DIAGNOSIS

**Varicose veins.**

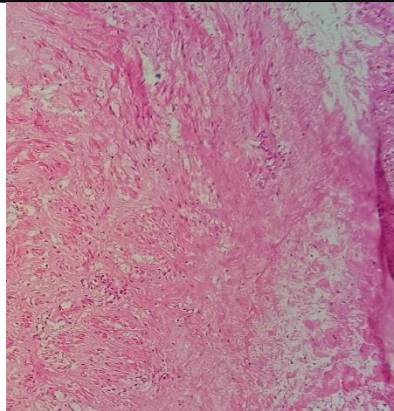

#### SPECIMEN

Varicose veins.

#### GROSS

Received multiple greyish white tissue piece.

#### Microscopy

Section examined shows dilated blood vessels with lining epithelium with surrounding by fibrocollagenous tissue.

No granuloma and no malignant cells seen.

**Note :** All biopsy specimen will be stored for 15 (fifteen)days, block and slides for 5(five) years only from the time of receipt at the laboratory. No request ,for any of the above ,will be entertained after the due date.

#### Reference

- i) Rosai and Ackerman's Surgical Pathology.
- ii) Modern Surgical Pathology.

**Gulshan Yadav, MD**  
Consultant Pathologist