

BANK OF AMERICA HEALTH CHECK-UP

VOUCHER

AT

APOLLO CLINICS

This voucher and the information set out herein (including any personal data) are provided to you (Employee) so you can avail the Health Check-Up at Service Provider. Bank of America, WTW & Vipul do not provide any personal data to Service Provider. If you choose to provide your personal data to Service Provider to avail the Health Check-Up, Service Provider will be accountable to you directly for its collection and use of your personal data in accordance with applicable law.

Service Provider will examine the bearer of this letter according to the following details:

Voucher Code	GBS HCU GGN/2019/3762		
Name of Beneficiary	Anshul Kumar		
Optional Test(s)	NO		
Package	Bank of America Comprehensive Package		
Date of Check-up	11-May-2019	Voucher Issue Date	02, May, 2019
Reporting Time	8.30 AM	Voucher Validity	Until the date of appointment mentioned on the voucher*
Centre Name & Address	Molecular Quest Healthcare Pvt Ltd.		
*Remarks:			
<ul style="list-style-type: none">• This voucher will be issued once only and no reissuance upon lost or expiry.• It will be collected by the clinic and cannot be re-used.• This Voucher is neither transferable or nor convertible to other monetary means.			

Important Instructions:

- Employee needs to carry this health check-up Voucher, Company ID card and Govt. photo ID proof for identification at the time of health check-up.
- Health Check-Up may take 4 – 5 hrs for completion on week days & 5 – 6 hrs on Saturdays
- Health Check Up report would be available within 48 hours of the check-up done. Employee should collect the report directly from the hospital help desk & can avail the consultation.

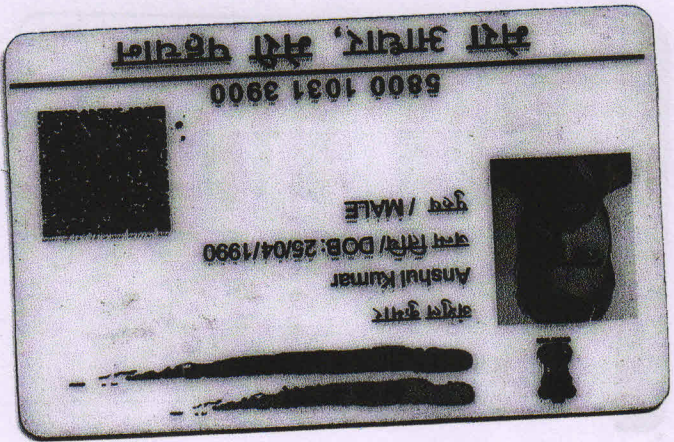


 भारत
 पोस्ट

पता: राम नगर, दयानंद नगरी, कौली गाँव
 राम नगर, दयानंद नगरी, कौली गाँव
 नज़र कौली मेला मण्डल, जलपुर,
 हरद्वार, हरद्वार,
 उत्तराखण्ड - 249401

5800 1031 3900

1047
 help @ india.gov.in
 www.india.gov.in


 © 2009

**We're better when
 we're connected®**

Deliver together
 Act responsibly
 Realize the power of our people
 Trust the team

In case of emergency:
 India SOACC 1.800.3000.3939
 APAC SOACC +65.6678.3939
 Americas SOACC +1.704.388.4685
 EMEA SOACC +44.20.7995.5555

1646725 11101545050-1 XT

BA Continuum India Pvt. Ltd.
 A wholly owned subsidiary of Bank of America Corporation

उपलब्ध ओ.पी.डी. सुविधाएँ

- हृदय रोग चिकित्सा
(Cardiology)
- बाल एवं भ्रूण रोग चिकित्सा
(Paediatrics & Fetal Medicine)
- बाल रोग चिकित्सा
(Paediatrics)
- स्त्री रोग चिकित्सा
(Gynaecology)
- हड्डी रोग चिकित्सा
(Orthopaedics)
- दन्त चिकित्सा
(Dental Care)
- सामान्य चिकित्सा
(General Physician)
- फिजियोथैरेपी
(Physiotherapy)
- चर्म रोग चिकित्सा
(Dermatology)
- मूत्र रोग चिकित्सा
(Urology)
- गुर्दा रोग चिकित्सा
(Nephrology)

उपलब्ध जाँच

- डायलिसिस (Dialysis)
- अल्ट्रासाउण्ड (Ultrasound)
- ईको (Echo)
- स्ट्रेस ईको (Stress Echo)
- टी.एम.टी. (T.M.T.)
- पी.एफ.टी. (Lung Function Test)
- ई.सी.जी. (E.C.G.)
- ई.ई.जी. (E.E.G.)
- एक्स-रे (X-Ray)
- मैमोग्राफी (Mammography)
- ओ.पी.जी. (Dental X-Ray)
- हॉल्टर टेस्ट (Holter Test)

Not for Medico Legal Purpose

Ref. No.:

Date:

Name of patient: Mr. Anshul Kumar	Age: 29	M/F: M
Consultant:	Speciality: Package	
MR No : MR006852	Visit No: OP014100	Date: 11-05-2019

Height - 177 cm
Weight - 88 kg
BMI - 28.11

B.P. - 100/70 mm Hg
Pulse - 80/min, regular

G/I
Pallor - nil
Icterus - nil
Oedema - nil
Lymphadenopathy - nil
Splenomegaly - nil

Chest - clinically nil
CVS - S1S2, normal character
Murmur - nil
Abdomen: - soft, Liver & Spleen NP

Vision - distance - 6/6 @ eye
near - N-5 @ eye

ENT, NOSE - nil
Ear - @ TM normal & no pain

Throat - nil

F/H Father has NIDDM.
CAD
NO Hx major past illness
Smoker - 5-6 cip/day
x 10 years
Alcohol - occasionally

Observations:

- ① overweight by 10-14
- ② Smoker / Takes Alcohol

Dr. Anshul

खून एवं मल-मूत्र की जाँच NABL द्वारा मान्यता प्राप्त MoIQ लैब द्वारा की जाती है।

सम्पर्क सूत्र: 0124-2224102 / 103 / 104 | Mob.: 8683061905, 8683061906

ओ.पी.डी. पर्ची का शुल्क केवल तीन दिन के लिए मान्य रहेगा।

Radiology Report

Name : Mr. Anshul Kumar
Age/Gender : 29 Y/M
Prescribed Doctor : Self

MR No : MR006852
Visit ID : OP014100
Report Date : 11-05-2019 12:15

Ultrasound

USG EXAMINATION : WHOLE ABDOMEN

Liver shows normal shape and size with homogenous echo texture. Intrahepatic biliary radicals are not dilated. No focal lesion is seen.

Gall bladder shows physiological distension and normal wall thickness. No calculus or mass is seen in the lumen.

CBD is normal in diameter. No calculus is seen

PV, Aorta & IVC show normal calibre. No evidence of para-aortic lymphadenopathy is seen.

Pancreas is normal in size, shape and echo texture.

Spleen is normal in shape, size and echo texture. *A small round splenunculus measuring approx 14 mm is seen adjacent to the splenic hilum. (Normal anatomical)*

Right kidney show normal shape & size. Cortico-medullary differentiation is maintained. Right kidney show no calculus or hydronephrosis.

Left kidney show normal shape & size. Cortico-medullary differentiation is maintained. Left kidney show no calculus or hydronephrosis.


No free fluid is seen in the intra-peritoneal cavity.

Urinary bladder is normal in shape, size and wall thickness. No mass or calculus is seen.

Prostate is normal in shape, size & echo texture. Volume of prostate is 13 ml.

IMP : Normal study.

PLEASE CORRELATE CLINICALLY


Dr. Pawan Joon
MD (Radio- diagnosis)

Radiology Report

Name : Mr. Anshul Kumar
Age/Gender : 29 Y/M
Prescribed Doctor : Self

MR No : MR006852
Visit ID : OP014100
Report Date : 11-05-2019 11:39

X-Ray

X-RAY CHEST PA VIEW

Rotated & mid expiratory radiograph.

Bilateral lung fields grossly normal.


Trachea is central.

Cardiac shadow grossly normal.

Both costo phrenic angles and domes of diaphragm are normal.

Visualized soft tissue and bony thoracic cage appears to be normal.

PLEASE CORRELATE CLINICALLY.


DR. PAWAN JOON
MD (Radio-diagnosis)