



CANDIDATE

Name: ROHAN SEHWAT
 Date of Birth: 16/02/1998 Age 21 Blood Group: A+
 Sex: Male Female Marital Status: Married Unmarried
 Address: 1184, Khastha No 795, K-Block, Near Oriental Bank, Mahipalpur, New Delhi, 110037
 Any allergy / Disability / Pre-existing disease: No
 Date: 07/05/19 Signature of Candidate:

CLINICAL FINDINGS

Height <u>175</u> Cms.	Weight <u>79.7</u> Kgs.	Near Vision: <u>N-5</u>	E. Vision: <u>N-5</u>	Hearing Left Ear: <u>Normal</u>
		Distant Vision: <u>4/6</u>	R. E. Vision: <u>4/6</u>	Right Ear: <u>Normal</u>
		Colour Vision: <u>Normal</u>		

BP: 112/80 mm of Hg Pulse Rate: 65/min, regular Resp. Rate: 14/min, regular
 CVS: Size of normal chamber, no murmur RS: clinically normal Abdomen: Soft - Liver & Spleen not palpable
 Any other Findings: Overweight by 5kg
WAL (+) normal

INVESTIGATIONS

BLOOD	CBC - Hb <u>16.3</u> gm%	TLC <u>4920</u> /cumm%	DLC - P <u>51</u> L <u>39</u> E <u>05</u> M <u>05</u>
	FBS <u>80</u> mg%	BUN <u>37.70</u> mg%	Creatinine <u>1.00</u> mg%
URINE Routine:	<u>NAD</u>		
X-Ray Chest:	<u>NAD</u>		ECG: <u>NAD</u>

CERTIFICATE

I Dr.: Rakesh Sharma
 hereby certify that I have examined Mr./Ms.: Rohan Sehrawat
 on 07/05/2019 and find him FIT / UNFIT for employment.
 Remarks if unfit: —

Dr. RAKESH SHARMA (Sr. Consultant)
 10685 Delhi Medical Council Reg. No. Address / Tel No. 9811618338

DECLARATION

I declare that the above information is true and correct to the best of my knowledge and I am not suffering from any disease / illness, the presence of which I have not revealed. I fully understand that any misrepresentation of this declaration could lead to the termination of my offer / appointment. In case of any discrepancy arising out of my declaration, I will undergo the medical check-up by the company's suggested doctor and their findings will be fully binding on me and action thereon towards my employment will be accepted by me. I give my consent to L&T to seek further information, if any, from me directly or from any appropriate doctor.
 Signature of Candidate: Date: 07/05/19

CERTIFICATE OF MEDICAL FITNESS

This is to certify that I have conducted the clinical examination

of Roham Sehrawat on 07/5/19

After reviewing the medical history and on clinical examination it has been found that he/she is

	Tick
<ul style="list-style-type: none"> • Medically Fit 	✓
<ul style="list-style-type: none"> • Fit with restrictions/recommendations <p>Though following restrictions have been revealed, in my opinion, these are not impediments to the job.</p> <p>1. <u>Overweight by 5kg</u></p> <p>2.</p> <p>3.</p> <p>However the employee should follow the advice/medication that has been communicated to him/her.</p> <p>Review after <u>life style modification</u> <u>physical activity</u> <u>↓ body wt.</u></p>	
<ul style="list-style-type: none"> • Currently Unfit. Review after _____ recommended • Unfit 	

Dr. *(Signature)*

Dr. BAKESH SHARMA
Medical Officer
M.B.B.S. (Sr. Consultant)
The Apollo Clinic, (Location)

This certificate is not meant for medico-legal purposes

विवेकानन्द आरोग्य केन्द्र

466 P, सेक्टर 12 A, नजदीक माधव भवन, गुरुग्राम
(भारत विकास परिषद् महाराणा प्रताप न्यास, गुरुग्राम द्वारा संचालित)



उपलब्ध ओ.पी.डी. सुविधाएँ

- हृदय रोग चिकित्सा (Cardiology)
- बाल एवं भ्रूण रोग चिकित्सा (Paediatrics & Fetal Medicine)
- बाल रोग चिकित्सा (Paediatrics)
- स्त्री रोग चिकित्सा (Gynaecology)
- हड्डी रोग चिकित्सा (Orthopaedics)
- दन्त चिकित्सा (Dental Care)
- सामान्य चिकित्सा (General Physician)
- फिजियोथैरेपी (Physiotherapy)
- चर्म रोग चिकित्सा (Dermatology)
- मूत्र रोग चिकित्सा (Urology)
- गुर्दा रोग चिकित्सा (Nephrology)

Ref. No.:

Date:

Name of patient: Mr. Rohan Sehrawat	Age: 21	M/F: M
Consultant:	Speciality: Package	
MR No : MR006637	Visit No: OP013589	Date: 07-05-2019

Height - 175 cm.

Weight - 79.7

BMI - 26.04

B.P. - 112/80 mm Hg

Pulse - 65/min, & Excessive occasional

G/E.

Extremities - Nil

Palp - Nil

edema - Nil

Lymphadenopathy - Nil

Vision: distant $\left\{ \begin{array}{l} 6/6 \text{ (L)} \\ 6/6 \text{ (R)} \end{array} \right.$

near - N5

color - Normal

BENT:

throat - NM

NOSE - NM

EAR - WAX (L) (R)

(L) TM, in fact & normal

No relevant F/H
No Hx. Past illness
No Admission of alcohol/drugs/smoking

System Exam:

chest - clinically normal

Abdomen - Soft

Liver - not enlarged

Spleen - not palpable

Observation:

o overweight by 5kg

(Signature)

Not for Medico Legal Purpose

रून एवं मल-मूत्र की जाँच NABL द्वारा मान्यता प्राप्त MoIQ लैब द्वारा की जाती है।

सम्पर्क सूत्र: 0124-2224102 / 103 / 104 | Mob.: 8683061905, 8683061906

ओ.पी.डी. पर्ची का शुल्क केवल तीन दिन के लिए मान्य रहेगा।

15/5/19

Govt:

- ① CBC - WNL
- ② LFT - mildly ~~decreased~~ decreased liver function
- ③ B.S. Normal
- ④ Creatinine - 1.0 mg%
- ⑤ blood urea - 37.7 mg%
- ⑥ X-ray chest - NG
- ⑦ ECG - WNL

Observation:

- ① Gain weight by 5kg
- ② Mildly decreased liver function

- Mr.
- ① To reduce body wt
 - ② ↑ Physical activity
 - ③ ↓ Reduced body weight
 - ④ Early & right diet

Signature

07-05-2019 13:48:32

Rohan Schrawat
Male 21Years

HR : 56 bpm
 P : 103 ms
 PR : 137 ms
 QRS : 88 ms
 QT/QTc : 417/404 ms
 P/QRS/T : 54/15/7 °
 RV5/SV1 : 1.758/1.078 mV

Diagnosis Information:
Sinus Bradycardia with Sinus Arrhythmia

Report Confirmed by:



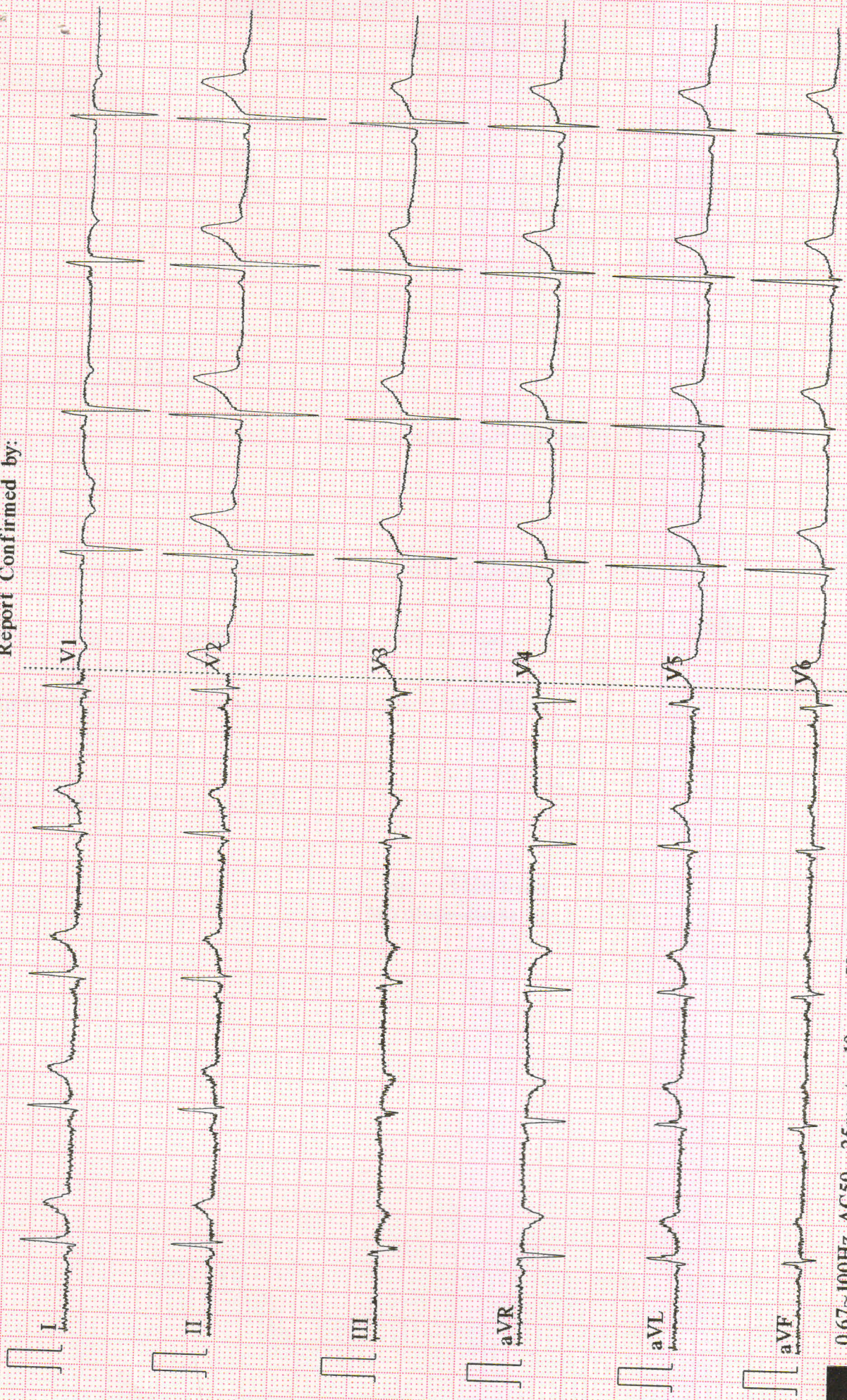

Radiology Report

Name : Mr. Rohan Sehrawat
Age/Gender : 21 Y/M
Prescribed Doctor : Self

MR No : MR006637
Visit ID : OP013589
Report Date : 08-05-2019 15:42

X-Ray

X-RAY CHEST PA VIEW

Bilateral lung fields appears to be clear. No obvious pulmonary parenchymal lesion is seen.


Trachea is central.

Cardiac configuration appears to be normal with normal cardio-thoracic ratio.

Both costo phrenic angles and domes of diaphragm are normal.

Visualized soft tissue and bony thoracic cage appears to be normal.

PLEASE CORRELATE CLINICALLY.


DR. PAWAN JOON
MD (Radio-diagnosis)



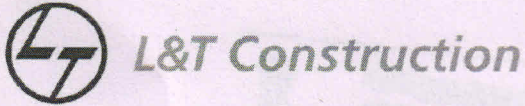

LTC/HQ/MC/PEMC/2032018/9456
L&T Construction – WETLE120304
HR – Kalpana

04/05/2019

Molecular Quest Healthcare Pvt Ltd
Vivekananda Arogya Kendra ,466P Sector 12A near madhav bhawan
Gurugram
Haryana 122001

Dear Sir / Madam,

Sub: L&T Pre-Employment Medical Checkup Package Rs.1100/-
on 08/05/2019 between 8.00 am and 8.30 am.

With reference to the arrangements we have made with you, we are directing the following candidate to undergo the **Pre-Employment Medical check-up** at your Clinic. Kindly provide necessary facilities for him/her in this regard.

Rohan

We request you to send the scanned copy of Medical Reports to (medicalcentre@Lntecc.com) and hard copy of Reports to below mentioned address, **clearly indicating his medical fitness for employment**. Bill for the charges may be sent to the below address directly for making payment.

L&T Medical Center – L&T Construction
P.B. No.979, Mount Poonamallee Road
Manapakkam
Chennai 600089
Phone: +91 44 22526028 / 6069

Thanking you,

Yours faithfully,
For L&T Medical Centre - L&T Construction
Dr.G. Sathappan
Senior Medical Officer

This is a system generated letter and do not require signature

Registered Office: L&T House, N. M. Marg, Ballard Estate, Mumbai - 400 001, INDIA
Licence No.: CIN - L99999MH1946PLC004768



भारत सरकार
GOVERNMENT OF INDIA



रोहन महारावत
Ronan Sehrawat
जन्म तिथि/ DOB: 16/02/1998
पुरुष / MALE

2393 6671 4725



मेरा आधार, मेरी पहचान



भारतीय विशिष्ट पहचान प्राधिकरण
UNIQUE IDENTIFICATION AUTHORITY OF INDIA

पता:

S/O सतीश कुमार महारावत,
1184/ खसरा न 795,
रिजक राम गली के ब्लॉक,
ओरिएण्टल बैंक ऑफ कॉमर्स
के पास, , महिपालपुर,
दक्षिण पश्चिमी दिल्ली,
दिल्ली/दिल्ली - 110037

Address:

S/O Satish Kumar Sehrawat, 1184/
khasra no 795, rijak ram gali k block,
near oriental bank of commerce, ...
Mahipalpur, South West Delhi,
Delhi - 110037



1947
1800 300 1947

help@uidai.gov.in

www.uidai.gov.in

P.O. Box No. 1947,
Bengaluru-560 001