

Patient Name RAJESH	Mrs. NISHA W/O	Client Name Ltd. (Rewari)	Lalita Memorial Hospital Pvt.	Specimen Received Specimen Type	15/05/19 Tissue
Age/Sex	20 Years/Female	Client Code	MolQ1652P	Collection Date	15/05/19
Patient ID	011905150401	Ref. Doctor		Report Date	22/05/19
Specimen ID	MOLQ/B-879/19				

SURGICAL PATHOLOGY REPORT

Ectopic pregnancy.

DIAGNOSIS

Atopic pregnancy.



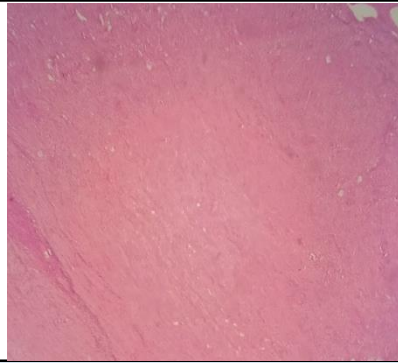

SPECIMEN

Ectopic pregnancy.

GROSS

Received 7x6cm long greyish white tissue piece.

Microscopy

Section examined shows trophoblastic cell with blood vessel, fibro collagenous tissue and decidual cells.

Note : All biopsy specimen will be stored for 15 (fifteen)days, block and slides for 5(five) years only from the time of receipt at the laboratory. No request ,for any of the above ,will be entertained after the due date.

Reference

- i) Rosai and Ackerman's Surgical Pathology.
- ii) Modern Surgical Pathology.


Gulshar
Consultant Pathologist