

Patient Name	Mrs. PREM DEVI	Client Name	Lifeaid Wellness Centre	Specimen Received	15/05/19
Age/Sex	42 Years/Female	Client Code	MolQ1476CM	Specimen Type	Tissue
Patient ID	011905150238	Ref. Doctor		Collection Date	15/05/19
Specimen ID	MOLQ/B-876/19(1)			Report Date	22/05/19

SURGICAL PATHOLOGY REPORT

Uterus

DIAGNOSIS

Leiomyoma.

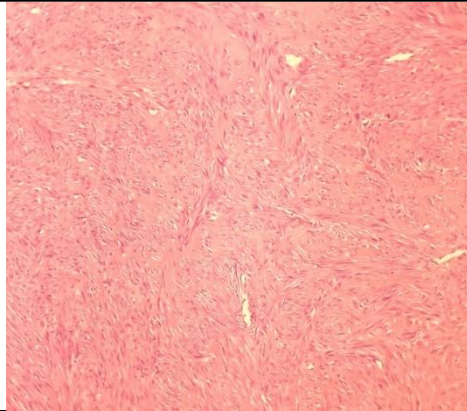

SPECIMEN

Uterus

GROSS

Received 11x5.2cm long uterus with cervix with fibroid 3x3.5cm.

Microscopy

Section examined shows
 Endometrium with proliferative phase.
 Myometrium with muscle bundles.
 Cervix with mononuclear inflammatory cells.
 Fibroid with interlacing muscle bundles.

Note : All biopsy specimen will be stored for 15 (fifteen)days, block and slides for 5(five) years only from the time of receipt at the laboratory. No request ,for any of the above ,will be entertained after the due date.

Reference

- i) Rosai and Ackerman's Surgical Pathology.
- ii) Modern Surgical Pathology.

Gulshan Yadav, MD
Consultant Pathologist