

Patient Name	Mr. RAMPAL	Client Name	Civil Hospital Sec-10	Specimen Received	14/05/19
Age/Sex	48 Years/Male	Client Code		Specimen Type	Tissue
Patient ID	011905140310	Ref. Doctor		Collection Date	14/05/19
Specimen ID	MOLQ/B-868/19			Report Date	22/05/19

SURGICAL PATHOLOGY REPORT

Fistula Ano-rectum

DIAGNOSIS

NON-SPECIFIC INFLAMMATION

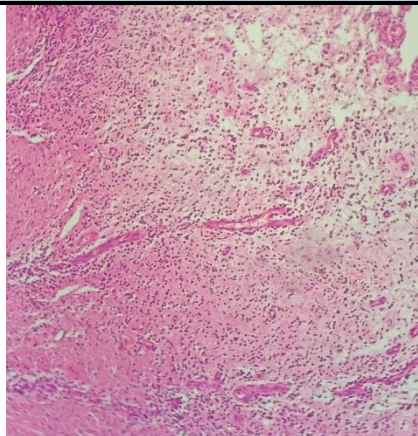

SPECIMEN

Fistula Ano-rectum

GROSS

Received 2.1 x1.6 cm cm long tubular piece with skin attached.

Microscopy

Section examined shows ulcerative lining epithelium. Deeper tissue shows fibrocollageneous cells, blood vessels with large number of mononuclear inflammatory cells, lymphocytes, plasma cells. No granuloma and no malignant cells seen.

Note : All biopsy specimen will be stored for 15 (fifteen)days, block and slides for 5(five) years only from the time of receipt at the laboratory. No request ,for any of the above ,will be entertained after the due date.

Reference

- i) Rosai and Ackerman's Surgical Pathology.
- ii) Modern Surgical Pathology.

Gulshan Yadav, MD
Consultant Pathologist