

Patient Name	SUMAIRA/ZURIMANZ	Client Name	Bandipora Collection Centre,	Specimen Received	11-May-2019
Age/Sex	39 Years/Female		Jammu & Kashmir	Specimen Type	Tissue
Patient ID	011905100386	Client Code	MolQ1849P	Collection Date	11-May-2019
Specimen ID	MOLQ/B-854-19	Ref. Doctor	HEALTH CREASANT LAB	Report Date	20-May-2019

SURGICAL PATHOLOGY REPORT

Uterus

DIAGNOSIS

SIMPLE CYST (OVARY)

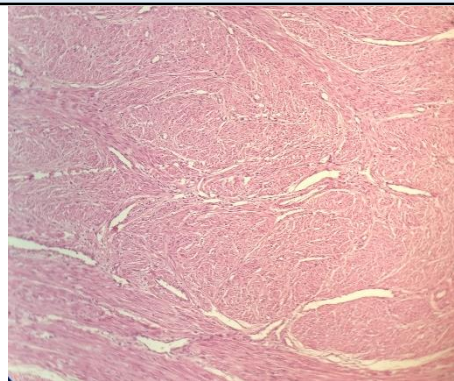

SPECIMEN

Uterus

GROSS

Received 10x4 cm uterus with cervix with bilateral adnexa, ovary size measuring 3x2.2 cm, 3.1x2.2 cm.

Microscopy

Section examined shows

1. Endometrium with proliferative phase
2. Myometrium with muscle bundles
3. Cervix with mononuclear inflammatory cells
4. Ovary with simple cyst and tube unremarkable
5. Other ovary and tube unremarkable

Note : All biopsy specimen will be stored for 15 (fifteen) days, block and slides for 5 (five) years only from the time of receipt at the laboratory. No request, for any of the above, will be entertained after the due date.

Reference

- i) Rosai and Ackerman's Surgical Pathology.
- ii) Modern Surgical Pathology.

A handwritten signature in black ink, appearing to read 'Gulshan'.

Gulshan Yadav, MD
Consultant Pathologist