

Patient Name	Mrs. ZAREEFA / BANDRPRE	Client Name	Bandipora Collection Centre, Jammu & Kashmir	Specimen Received	11-May-2019
Age/Sex	50 Years/F	Client Code		Specimen Type	Tissue
Patient ID	011905100392	Ref. Doctor		Collection Date	11-May-2019
Specimen ID	MOLQ/B-856/19			Report Date	18-May-2019

SURGICAL PATHOLOGY REPORT

Gall bladder

DIAGNOSIS

CHOLECYSTITIS

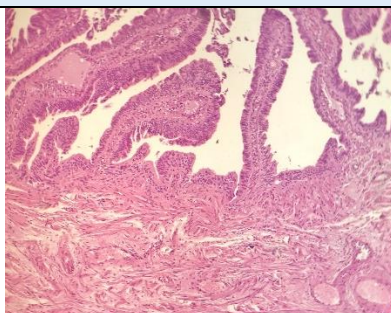

SPECIMEN

Gall bladder

GROSS

Received 6.2 x 2.1 cm long gall bladder without stones.

Microscopy

- Section examined shows ulcerative mucosa and Rokitansky Aschoff sinus (irregularly shaped tubular structures lined by cuboidal lining epithelium with round to oval nucleus) with fibrocollagenous tissue and inflammatory cells (lymphocytes).

Note : All biopsy specimen will be stored for 15 (fifteen) days, block and slides for 5 (five) years only from the time of receipt at the laboratory. No request, for any of the above, will be entertained after the due date.

Reference

- Rosai and Ackerman's Surgical Pathology.
- Modern Surgical Pathology.

A handwritten signature in black ink, appearing to read 'Gulshan', written over a light blue rectangular background.

Gulshan Yadav, MD
Consultant Pathologist