

Patient Name	AMNA/TA SHAH	Client Name	Bandipora Collection Centre,	Specimen Received	11-May-2019
Age/Sex	40 Years/F		Jammu & Kashmir	Specimen Type	Tissue
Patient ID	011905100383	Client Code		Collection Date	11-May-2019
Specimen ID	MOLQ/B-855/19	Ref. Doctor	HEALTH CREASANT LAB	Report Date	18-May-2019

SURGICAL PATHOLOGY REPORT

Uterus

DIAGNOSIS

CHRONIC CERVICITIS

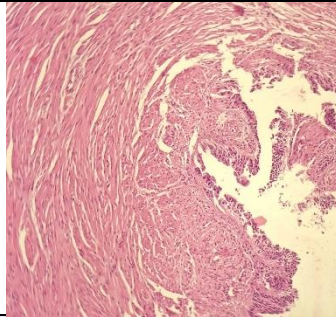

SPECIMEN

Uterus

Microscopy

Section examined shows

1. Endometrium with proliferative phase
2. Myometrium with muscle bundles
3. Cervix with mononuclear inflammatory cells
4. Ovary with simple cyst and tube unremarkable
5. Other ovary with simple cyst and tube unremarkable

Note : All biopsy specimen will be stored for 15 (fifteen) days, block and slides for 5 (five) years only from the time of receipt at the laboratory. No request, for any of the above, will be entertained after the due date.

Reference

- i) Rosai and Ackerman's Surgical Pathology.
- ii) Modern Surgical Pathology.

Gulshan Yadav, MD
Consultant Pathologist