

Patient Name Mr. SAFIR
Age/Sex 60 Years/Male
Patient ID 011905070204
Specimen ID MOLQ/B-809-19

Client Name Khan Diagnostic Centre
Client Code MolQ1809CM
ReferBy

Specimen Received 07/05/19
Specimen Type Tissue
Collection Date 07/05/19
Report Date 14/05/19

SURGICAL PATHOLOGY REPORT

Ulcerative Colitis

ULCERATIVE COLITIS

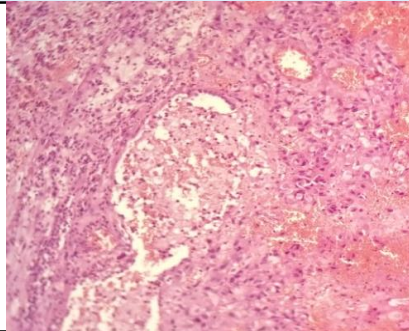

SPECIMEN

Ulcerative Colitis

GROSS

Received multiple greyish white tissue piece.

Microscopy

Section examined shows mucosal lining epithelium and submucosal glands with presence of crypt abscess filled with polymorphs and lymphocytes. No malignant cells and no granuloma seen.

Note : All biopsy specimen will be stored for 15 (fifteen) days, block and slides for 5 (five) years only from the time of receipt at the laboratory. No request for any of the above, will be entertained after the due date.

Reference

- i) Rosai and Ackerman's Surgical Pathology.
- ii) Modern Surgical Pathology.



Gulshan Yadav, MD
Consultant Pathologist