

Patient Name	Ms. GH RASOOL A PORA	Client Name	Tantray Labs, Jammu & Kashmir	Specimen Received	07-May-2019
Age/Sex	60/Female	Client Code	MolQ1849P	Specimen Type	Tissue
Patient ID	011905070155	Ref. Doctor		Collection Date	07-May-2019
Specimen ID	MOLQ/B-814-19			Report Date	14-May-2019

SURGICAL PATHOLOGY REPORT

Swelling Foot

DIAGNOSIS

HYPERKERATOTIC LESION

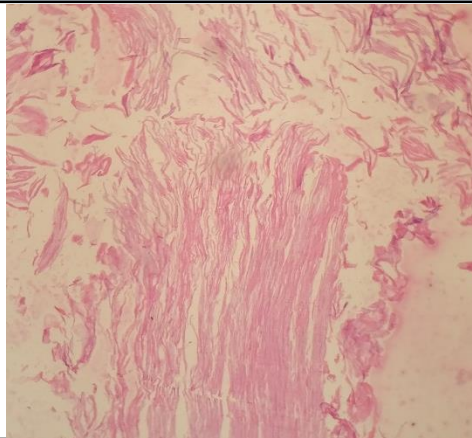

SPECIMEN

Swelling Foot

GROSS

Received 1x1cm greyish white tissue piece.

Microscopy

1. Section examined shows abundant keratin flakes with parakeratosis only.
2. No granuloma and no malignant cells seen.

Note : All biopsy specimen will be stored for 15 (fifteen) days, block and slides for 5 (five) years only from the time of receipt at the laboratory. No request, for any of the above, will be entertained after the due date.

Reference

- i) Rosai and Ackerman's Surgical Pathology.
- ii) Modern Surgical Pathology.

Gulshan Yadav, MD
Consultant Pathologist