

Patient Name	GHULAM RASOOL SHAH 148 KUNAN	Client Name	Apollo Laboratories CC, Jammu & Kashmir	Specimen Received	03/05/19
Age/Sex	58 Years/Male	Client Code	MolQ1961P	Specimen Type	Tissue
Patient ID	011905020084	ReferBy	DR.G.M SHEIKH MS	Collection Date	03/05/19
Specimen ID	MOLQ/B-766/19			Report Date	12/05/19

SURGICAL PATHOLOGY REPORT

Gall Bladder

CHOLECYSTITIS WITH CHOLELITHIASIS

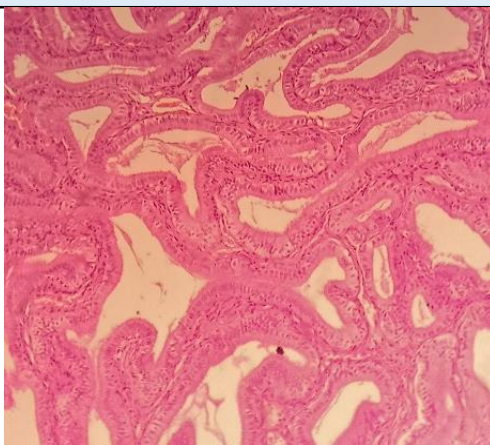

SPECIMEN

Gall Bladder

GROSS

Received 6.3x2.2cm long gall bladder already cut open.

Microscopy

Section examined shows ulcerative mucosa and Rokitansky-Aschoff sinuses (irregularly shaped tubular structures lined by cuboidal lining epithelium with round to oval nucleus) with fibro collagenous tissue and inflammatory cells (lymphocytes).

Note : All biopsy specimen will be stored for 15 (fifteen) days, block and slides for 5 (five) years only from the time of receipt at the laboratory. No request for any of the above, will be entertained after the due date.

Reference

- Rosai and Ackerman's Surgical Pathology.
- Modern Surgical Pathology.

A handwritten signature in black ink, appearing to read 'Gulshan', written over a light blue rectangular background.

Gulshan Yadav, MD
Consultant Pathologist