

Patient Name	Mr. RATAN	Client Name	Vedic Hospital	Specimen Received	07/05/19
Age/Sex	42 Years/Male	Client Code	MolQ1492CM	Specimen Type	Tissue
Patient ID	011905070172	Ref. Doctor		Collection Date	07/05/19
Specimen ID	MOLQ/B-810/19			Report Date	13/05/19

SURGICAL PATHOLOGY REPORT

Appendix

DIAGNOSIS

ACUTE APPENDICITIS

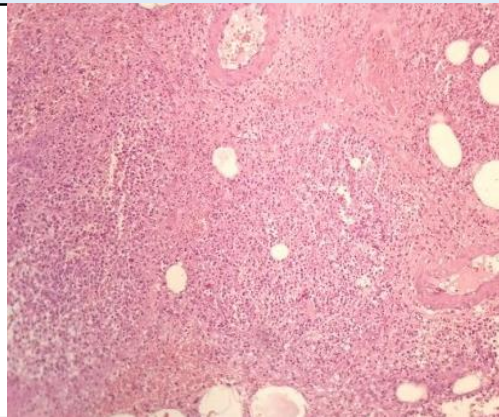

SPECIMEN

Appendix

GROSS

Received 6.7x1.2cm greyish white tissue piece cut section shows fecolith.

Microscopy

Section examined shows lymphoid follicles with ulcerative mucosa. Deeper tissue shows inflammatory cells (polymorphs, lymphocytes and few histiocytes).

Note : All biopsy specimen will be stored for 15 (fifteen)days, block and slides for 5(five) years only from the time of receipt at the laboratory. No request ,for any of the above ,will be entertained after the due date.

Reference

- i) Rosai and Ackerman's Surgical Pathology.
- ii) Modern Surgical Pathology.

A handwritten signature in black ink, appearing to read 'Gulshan Yadav'.

**Gulshan Yadav, MD
Consultant Pathologist**