

Patient Name	Ms. JANA BEGAM 209	Client Name	Apollo Laboratories CC, Jammu & Kashmir	Specimen Received	07/05/19
PUNZWA		Code	MolQ1961P	Specimen Type	Tissue
Age/Sex	45 Years/Female	Ref. Doctor	PROF G M SHEIKH MS	Collection Date	07/05/19
Patient ID	011905070137			Report Date	13/05/19
Specimen ID	MOLQ/B-812/19				

SURGICAL PATHOLOGY REPORT

Uterus

DIAGNOSIS

Endometrial polyp.

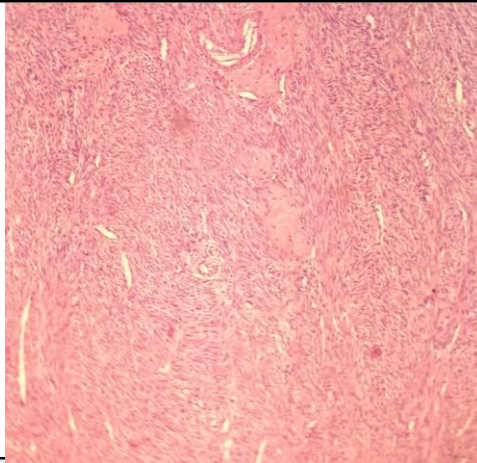

SPECIMEN

Uterus

GROSS

Received 8x4cm uterus with cervix cut section shows 3x2cm endometrial polyp.

Microscopy

Section examined shows
 Endometrium with proliferative phase.
 Myometrium with muscle bundles.
 Cervix with mononuclear inflammatory cells.
 Polyp shows endometrial glands and stroma shows.

Note : All biopsy specimen will be stored for 15 (fifteen) days, block and slides for 5 (five) years only from the time of receipt at the laboratory. No request, for any of the above, will be entertained after the due date.

Reference

- i) Rosai and Ackerman's Surgical Pathology.
- ii) Modern Surgical Pathology.

A handwritten signature in black ink, appearing to read 'Gulshan', written over a light blue rectangular background.

Gulshan Yadav, MD
Consultant Pathologist