

Patient Name Ms. FHOLWATI
Age/Sex 40 Years/Female
Patient ID 011905040258
Specimen ID MOLQ/B-785/19

Client Name Arban Hospital
Code MolQ1684P
Ref. Doctor

Specimen Received 04/05/19
Specimen Type Tissue
Collection Date 04/05/19
Report Date 13/05/19

SURGICAL PATHOLOGY REPORT

Gall Bladder

DIAGNOSIS

CHOLECYSTITIS

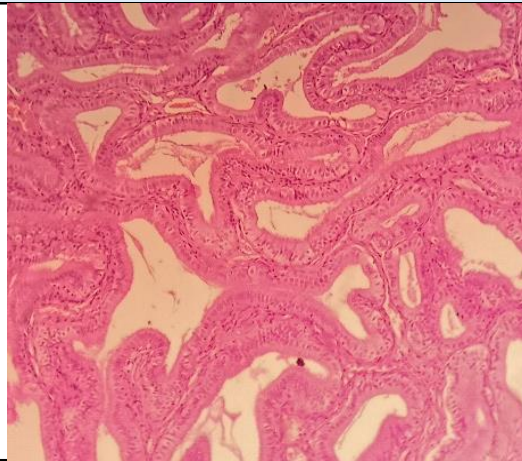

SPECIMEN

Gall Bladder

GROSS

Received 2.3x1.8 cm greyish white tissue piece without stones .


Microscopy

Section examined shows ulcerative mucosa and Rokitansky-Aschoff sinus (irregularly shaped tubular structures lined by cuboidal lining epithelium with round to oval nucleus) with fibro collagenous tissue and inflammatory cells (lymphocytes).

Note : All biopsy specimen will be stored for 15 (fifteen)days, block and slides for 5(five) years only from the time of receipt at the laboratory. No request ,for any of the above ,will be entertained after the due date.

Reference

- i) Rosai and Ackerman's Surgical Pathology.
- ii) Modern Surgical Pathology.



Gulshan Yadav, MD
Consultant Pathologist