

Patient Name	Mrs. UGANTA YADAV	Client Name	Sona Devi Hospital	Specimen Received	05/05/19
Age/Sex	34 Years/Female	Client Code	MolQ1233P	Specimen Type	Tissue
Patient ID	011905050049			Collection Date	05/05/19
Specimen ID	MOLQ/B-794/19			Report Date	10/05/19

SURGICAL PATHOLOGY REPORT

HEMORRHOIDS

HEMORRHOIDS

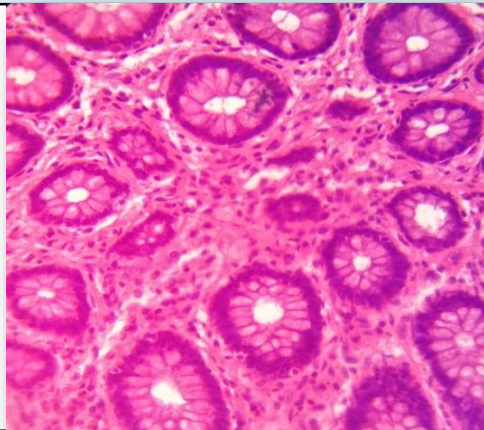

SPECIMEN HEMORRHOIDS

GROSS

Received multiple greyish white tissue piece.

Microscopy

Section examined shows submucosal glands, fibro collagenous tissue with blood vessels.No granuloma and no malignant cells seen.

Note : All biopsy specimen will be stored for 15 (fifteen) days, block and slides for 5 (five) years only from the time of receipt at the laboratory. No request for any of the above, will be entertained after the due date.

Reference

- i) Rosai and Ackerman's Surgical Pathology.
- ii) Modern Surgical Pathology.

**Gulshan Yadav, MD
Consultant Pathologist**