Patient Name Client Name Pushpanjali Hospital (Rewari) Specimen Received Mrs. MUKESH 04/05/19 Age/Sex 40 Years/Female Code MolQ1789CM Specimen Type Tissue Patient ID 011905040333 Ref. Doctor DR KULDEEP **Collection Date** 04/05/19 Specimen ID MOLQ/B-788/19 Report Date 10/05/19

SURGICAL PATHOLOGY REPORT

Left breast Fibroadenoma

DIAGNOSIS

Benign breast lesion.

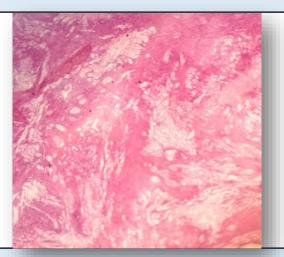

SPECIMEN

Left breast Fibroadenoma

GROSS

Received 4.2x3cm well encapsulated greyish white tissue piece.

Microscopy

Section examined shows cystically dilated ducts with cuboidal epithelium with small round nucleus surrounded by fibro collagenous tissue. No granuloma seen. No malignant cells seen.

Note: All biopsy specimen will be stored for 15 (fifteen)days, block and slides for 5(five) years only from the time of receipt at the laboratory. No request ,for any of the above ,will be entertained after the due date.

Reference

- Rosai and Ackerman's Surgical Pathology. i)
- ii) Modern Surgical Pathology.

Gulshan Yadav, MD **Consultant Pathologist**

Report generated at MolQ Laboratory, Gurgaon