

Patient Name	Ms. MUBEENA B WAYI	Client Name	Tantray Labs, Jammu &	Specimen Received	03/05/19
Age/Sex	40 Years/Female	Client Code	MolQ1849P	Specimen Type	Tissue
Patient ID	011905030422	Client Code	MolQ1849P	Collection Date	03/05/19
Specimen ID	MOLQ/B-777/19			Report Date	07/05/19

SURGICAL PATHOLOGY REPORT

Gall Bladder

CHOLECYSTITIS AND CHOLELITHIASIS

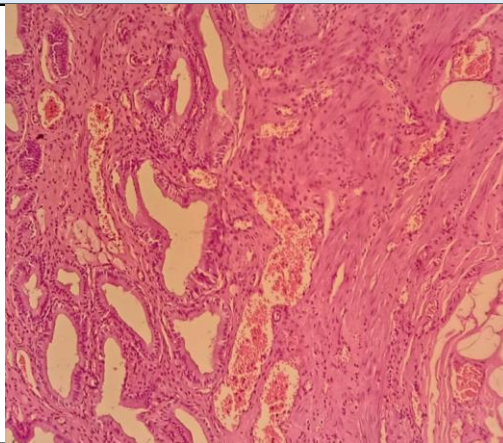

SPECIMEN
Gall Bladder

GROSS
Received 6.9x2.4 cm long gall bladder. Cut section shows stones.

Microscopy

Section examined shows ulcerative mucosa and Rokitansky-Aschoff sinuses (irregularly shaped tubular structures lined by cuboidal lining epithelium with round to oval nucleus) with fibrocollagenous tissue and inflammatory cells (lymphocytes).

Note : All biopsy specimen will be stored for 15 (fifteen) days, block and slides for 5 (five) years only from the time of receipt at the laboratory. No request for any of the above, will be entertained after the due date.

Reference

- i) Rosai and Ackerman's Surgical Pathology.
- ii) Modern Surgical Pathology.

Gulshan Yadav, MD
Consultant Pathologist