Patient Name Age/Sex Patient ID Specimen ID

Ms. PARVEENA 30 Years/Female 011905020079 MOLQ/B-768/19

Client Name & Kashmir Ref. Doctor

PROF G M SHEIKH MS

Apollo Laboratories CC, JammuSpecimen Received Specimen Type **Collection Date**

Report Date

03/05/2019 Tissue 03/05/2019 05/05/2019

SURGICAL PATHOLOGY REPORT

GALL BLADDER.

DIAGNOSIS

CHOLECYSTITIS WITH CHOLELITHIASIS

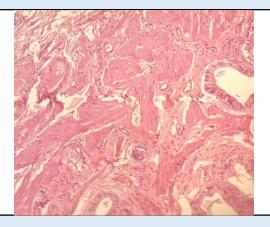

SPECIMEN

Gall Bladder.

GROSS

Received 7x3.2cm greyish white tissue piece.

Microscopy

1. Section examined shows ulcerative mucosa and rokitansky aschoff sinus (irregularly shaped tubular structures lined by cuboidal lining epithelium with round to oval nucleus) with fibro collagenous tissue and inflammatory cells (lymphocytes).

Note: All biopsy specimen will be stored for 15 (fifteen)days, block and slides for 5(five) years only from the time of receipt at the laboratory. No request ,for any of the above ,will be entertained after the due date.

Reference

- i) Rosai and Ackerman's Surgical Pathology.
- ii) Modern Surgical Pathology.

Gulshan Yadav, MD **Consultant Pathologist**

Report generated at MolQ Laboratory, Gurgaon