

| | | | | | |
|---------------------|-----------------|--------------------|---|--------------------------|------------|
| Patient Name | Mrs. MANJU | Client Name | Lalita Memorial Hospital Pvt. Ltd. (Rewari) | Specimen Received | 30/04/2019 |
| Age/Sex | 40 Years/Female | Client Code | MolQ1652P | Specimen Type | Tissue |
| Patient ID | 011904300364 | Ref. Doctor | | Collection Date | 30/04/2019 |
| Specimen ID | MOLQ/B-756/19 | | | Report Date | 04/05/2019 |

SURGICAL PATHOLOGY REPORT

Endometrium

DIAGNOSIS

Kindly co-relate clinically

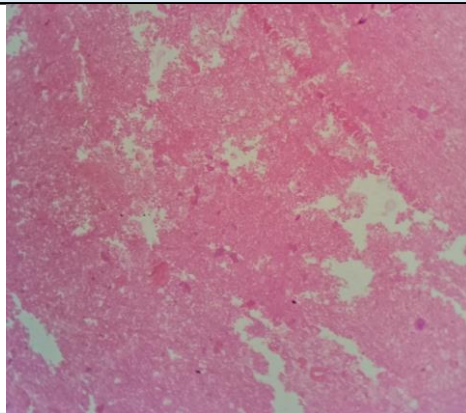

SPECIMEN

Endometrium

GROSS

Received blood autolyzed greyish white tissue piece.

Microscopy

Autolyzed tissue received section examined shows only fibrin no endometrial glands and no stromal cells seen.

Note : All biopsy specimen will be stored for 15 (fifteen)days, block and slides for 5(five) years only from the time of receipt at the laboratory. No request ,for any of the above ,will be entertained after the due date.

Reference

- i) Rosai and Ackerman's Surgical Pathology.
- ii) Modern Surgical Pathology.

**Gulshan Yadav, MD
Consultant Pathologist**