

Patient Name	Mr. GANPATSHA	Client Name	Bandipora Collection Centre,	Specimen Received	30/04/2019
Age/Sex	56 Years/Male	Client Code	Jammu & Kashmir	Specimen Type	Tissue
Patient ID	011904300095	Ref. Doctor	DR ISHFAQ	Collection Date	30/04/2019
Specimen ID	MOLQ/B-752/19			Report Date	04/05/2019

SURGICAL PATHOLOGY REPORT

Circumcision

DIAGNOSIS

Non specific inflammation.

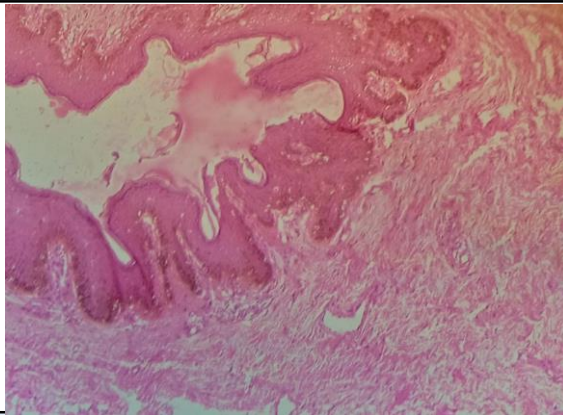

SPECIMEN

Circumcision

GROSS

Received two tissue pieces measuring 5x2,3x2cm greyish white.

Microscopy

Section examined shows Squamous lining epithelium with round nucleus deeper tissue shows fibro collagenous cells and blood vessels, dermis shows inflammatory cells . No granuloma and no malignant cells seen .

Note : All biopsy specimen will be stored for 15 (fifteen)days, block and slides for 5(five) years only from the time of receipt at the laboratory. No request ,for any of the above ,will be entertained after the due date.

Reference

- i) Rosai and Ackerman's Surgical Pathology.
- ii) Modern Surgical Pathology.

Gulshan Yadav, MD
Consultant Pathologist