

Patient Name	Mr. ASIF /GOOL	Client Name	Patients Care Clinical	Specimen Received	30/04/2019
Age/Sex	25 Years/Male		Laboratory, Jammu & Kashmir	Specimen Type	Tissue
Patient ID	011904290408	Client Code	MolQ1839P	Collection Date	30/04/2019
Specimen ID	MOLQ/B-751/19	Ref. Doctor	SALMAN KHURSHID MD	Report Date	04/05/2019

SURGICAL PATHOLOGY REPORT

Ear biopsy

DIAGNOSIS

Suggestive of benign keratin lesion



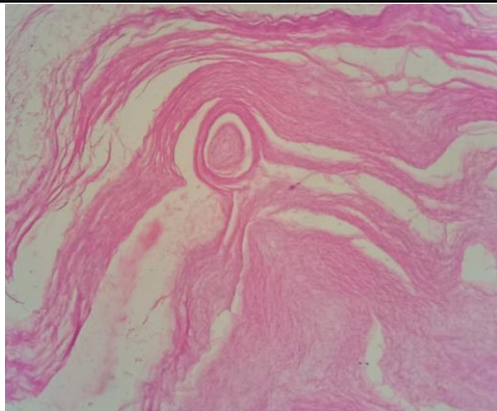

SPECIMEN

Ear biopsy

GROSS

Received 1x1cm greyish white tissue piece.

Microscopy

Section examined shows keratin flakes. No granuloma and malignant cells seen.

Note : All biopsy specimen will be stored for 15 (fifteen)days, block and slides for 5(five) years only from the time of receipt at the laboratory. No request ,for any of the above ,will be entertained after the due date.

Reference

- i) Rosai and Ackerman's Surgical Pathology.
- ii) Modern Surgical Pathology.

Gulshan Yadav, MD
Consultant Pathologist