

Patient Name	Ms. RAJBALA-29486	Client Name	Pushpanjali Hospital (Rewari)	Specimen Received	29/04/2019
Age/Sex	42 Years/Female	Client Code	MolQ1789CM	Specimen Type	Tissue
Patient ID	011904290318	Ref. Doctor	DR KIRAN	Collection Date	29/04/2019
Specimen ID	MOLQ/B-746/19			Report Date	04/05/2019

SURGICAL PATHOLOGY REPORT

Right ovarian cyst

DIAGNOSIS

Dermoid cyst

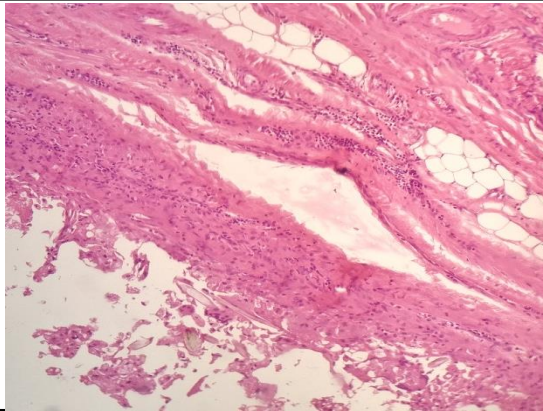

SPECIMEN

Right ovarian cyst

GROSS

Received multiple greyish white tissue piece measuring 6x4cm already cut open with necrotic material.

Microscopy

Section examined shows ovarian tissue , fibro collagenous tissue, blood vessels nerve bundles, keratin.

Note : All biopsy specimen will be stored for 15 (fifteen)days, block and slides for 5(five) years only from the time of receipt at the laboratory. No request ,for any of the above ,will be entertained after the due date.

Reference

- i) Rosai and Ackerman's Surgical Pathology.
- ii) Modern Surgical Pathology.

Gulshan Yadav, MD
Consultant Pathologist