

Patient Name	ALI MOHD	Client Name	Tantray Labs, Jammu & Kashmir	Specimen Received	28-Apr-2019
Age/Sex	70/M	Client Code		Specimen Type	Tissue
Patient ID	011904280420	Ref. Doctor		Collection Date	28-Apr-2019
Specimen ID	MOLQ/B-740-19			Report Date	05-May-2019

SURGICAL PATHOLOGY REPORT

Proliferative Stenosing Growth (Ascending Colon)

DIAGNOSIS

NON-SPECIFIC INFLAMMATION
Advised: Radiological co-relation.



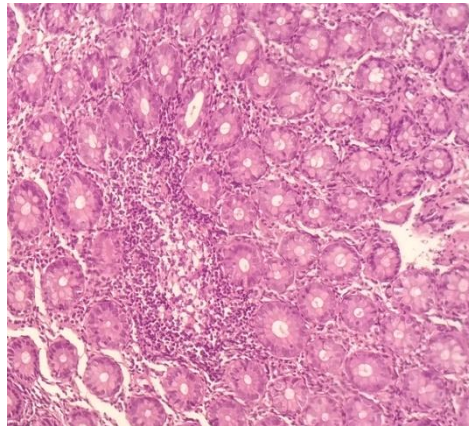

SPECIMEN

Proliferative Stenosing Growth
(Ascending Colon)

Microscopy

- Section examined shows mucosal lining epithelium with columnar cells and round to oval nucleus with submucosal glands and mononuclear inflammatory cells.

Note : All biopsy specimen will be stored for 15 (fifteen) days, block and slides for 5 (five) years only from the time of receipt at the laboratory. No request, for any of the above, will be entertained after the due date.

GROSS

Received tiny greyish white tissue piece.

Reference

- Rosai and Ackerman's Surgical Pathology.
- Modern Surgical Pathology.

Gulshan Yadav, MD
Consultant Pathologist