

Patient Name	UMESH	Client Name	Swastik Path Lab, Badshahpur	Specimen Received	27/04/19
Age/Sex	29 YRS/M	Client Code		Specimen Type	Tissue
Patient ID	011904270169	Ref. Doctor		Collection Date	27/04/19
Specimen ID	MOLQ/B-732/19			Report Date	30/04/19

SURGICAL PATHOLOGY REPORT
Abscess of throat

DIAGNOSIS

Infective lesion.

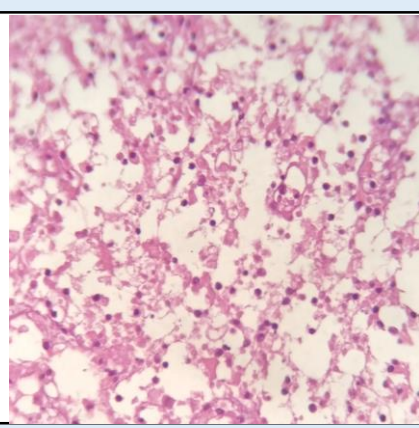

SPECIMEN
Abscess of throat

GROSS
Received multiple greyish white tissue piece.

Microscopy

Section examined shows Squamous fibro collagenous tissue polymorphs, pus cells blood vessels with necrosis.
No granuloma and no malignant cells seen.

Note : All biopsy specimen will be stored for 15 (fifteen)days, block and slides for 5(five) years only from the time of receipt at the laboratory. No request ,for any of the above ,will be entertained after the due date.

Reference

- i) Rosai and Ackerman's Surgical Pathology.
- ii) Modern Surgical Pathology.


Gulshan Yadav, MD
Consultant Pathologist

Report generated at MolQ Laboratory, Gurgaon