

Patient Name	PANKAJ	Client Name	Rathore Hospital	Specimen Received	26/04/19
Age/Sex	24 YRS/M	Client Code		Specimen Type	Tissue
Patient ID	011904260227	Ref. Doctor		Collection Date	26/04/19
Specimen ID	MOLQ/B-727/19			Report Date	30/04/19

SURGICAL PATHOLOGY REPORT

Appendix

DIAGNOSIS

ACUTE APPENDICITIS.

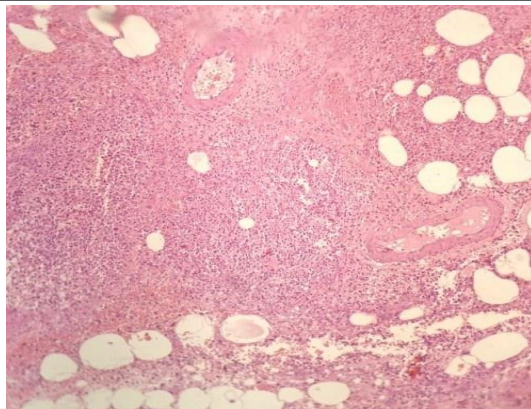

SPECIMEN

Appendix

GROSS

Received 5.1x1.2cm long appendix cut section shows fecolith.

Microscopy

- Section examined shows lymphoid follicles with ulcerative mucosa. Deeper tissue shows inflammatory cells (polymorphs and lymphocytes).

Note : All biopsy specimen will be stored for 15 (fifteen)days, block and slides for 5(five) years only from the time of receipt at the laboratory. No request ,for any of the above ,will be entertained after the due date.

Reference

- Rosai and Ackerman's Surgical Pathology.
- Modern Surgical Pathology.

Gulshan Yadav, MD
Consultant Pathologist