

Patient Name	Ms. HALEEMA	Client Name	Bandipora Collection	Specimen Received	25/04/2019
/GUREZ			Centre, Jammu & Kashmir	Specimen Type	Tissue
Age/Sex	42Years/Female	Client Code	MolQ1929P	Collection Date	25/04/2019
Patient ID	011904230245	Ref. Doctor		Report Date	27/04/2019
Specimen ID	MOLQ/B-720/19				

SURGICAL PATHOLOGY REPORT

Uterus

DIAGNOSIS

Leiomyoma

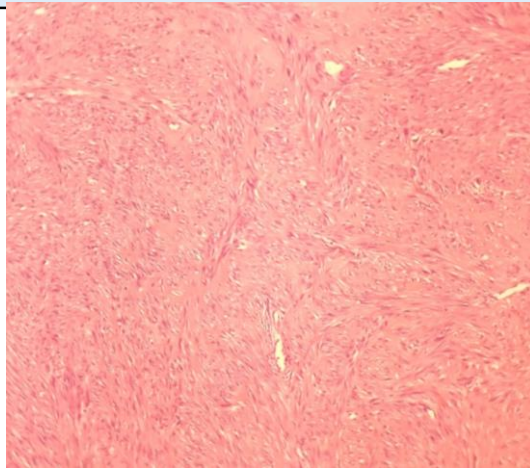

SPECIMEN

Uterus

GROSS

Received 12x5.5cm uterus with cervix cut section shows large fibroid measuring 5x5cm and obliterating endometrial cavity ovary size 5x2,4.2x2.1cm .

Microscopy

Section examined shows
 Fibroid with interlacing muscle bundles.
 Cervix with mononuclear inflammatory cells.
 Ovary with simple and tube unremarkable.
 Other ovary and tube unremarkable.

Note : All biopsy specimen will be stored for 15 (fifteen)days, block and slides for 5(five) years only from the time of receipt at the laboratory. No request ,for any of the above ,will be entertained after the due date.

Reference

- i) Rosai and Ackerman's Surgical Pathology.
- ii) Modern Surgical Pathology.

Gulshan Yadav, MD
Consultant Pathologist