

Patient Name	Baby. PURVI	Client Name	Sunrise Diagnostic Centre,	Specimen Received	26-Apr-2019
Age/Sex	04/F		Agra	Specimen Type	Tissue
Patient ID	011904260036	Client Code	MolQ1358CM	Collection Date	26-Apr-2019
Specimen ID	MOLQ/B-725-19	Ref. Doctor		Report Date	27-Apr-2019

SURGICAL PATHOLOGY REPORT

True Hermophrodite?

DIAGNOSIS

Kindly, co-relate the results with clinical and radiological findings.

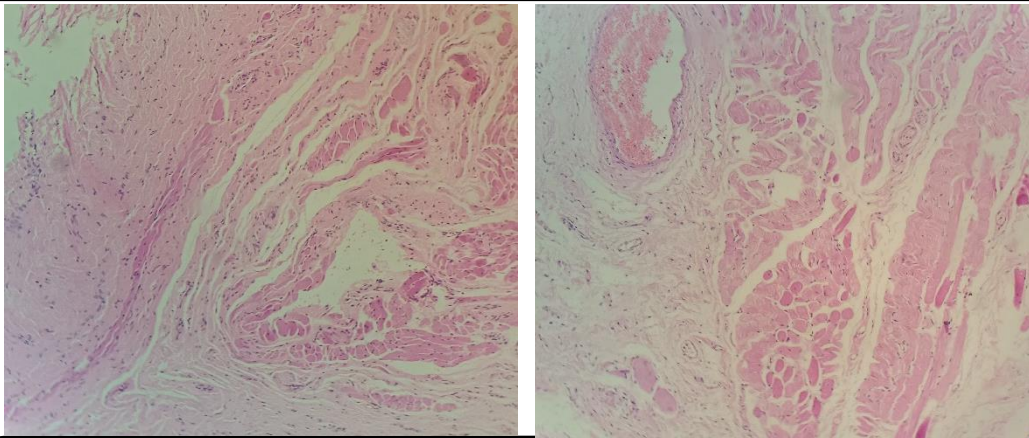

SPECIMEN

True Hermophrodite?

GROSS

Received two slides labeled as B 2761-19 A, 2761-19 B.

Microscopy

- Section examined from both the slides shows loose fibrocollagenous tissue, muscle bundles, blood vessels, nerve bundles and mature adipose cells. No evidence of seminiferous tubules or ovarian tissue were present.

Note : All biopsy specimen will be stored for 15 (fifteen)days, block and slides for 5(five) years only from the time of receipt at the laboratory. No request ,for any of the above ,will be entertained after the due date.

Reference

- Rosai and Ackerman's Surgical Pathology.
- Modern Surgical Pathology.

Gulshan Yadav, MD
Consultant Pathologist