

| | | | | | |
|---------------------|------------------|--------------------|----------------------|--------------------------|------------|
| Patient Name | Ms. SAVITA 29559 | Client Name | Pushpanjali Hospital | Specimen Received | 24/04/2019 |
| Age/Sex | 48 Years/Female | (Rewari) | | Specimen Type | Tissue |
| Patient ID | 011904240307 | Code | MolQ1789CM | Collection Date | 24/04/2019 |
| Specimen ID | MOLQ/B-716/19(A) | Ref. Doctor | DR.KULDEEP | Report Date | 27/04/2019 |

SURGICAL PATHOLOGY REPORT

Lipoma upper back.

DIAGNOSIS

Lipoma

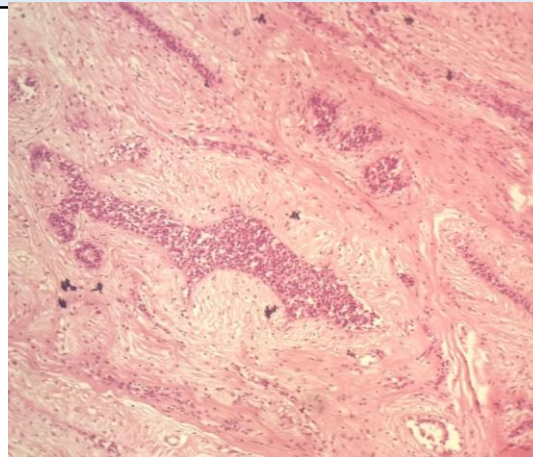

SPECIMEN

Lipoma upper back.

GROSS

Received autolyzed 5x4.8cm greyish white tissue piece.

Microscopy

Section examined shows mature adipose cells with fibrocollagenous tissue and few inflammatory cells. No malignant and no granuloma seen.

Note : All biopsy specimen will be stored for 15 (fifteen)days, block and slides for 5(five) years only from the time of receipt at the laboratory. No request ,for any of the above ,will be entertained after the due date.

Reference

- i) Rosai and Ackerman's Surgical Pathology.
- ii) Modern Surgical Pathology.

Gulshan Yadav, MD
Consultant Pathologist