

Patient Name	Mrs. SEEMA DEVI	Client Name	Accurate Path (C), Agra	Specimen Received	23/04/19
Age/Sex	45 Years/Female	Client Code	MolQ1671CM	Specimen Type	Tissue
Patient ID	011904230014	Ref. Doctor		Collection Date	23/04/19
Specimen ID	MOLQ/B-704/19			Report Date	26/04/19

SURGICAL PATHOLOGY REPORT

Product from uterus

DIAGNOSIS

Kindly Co-relate Clinically.

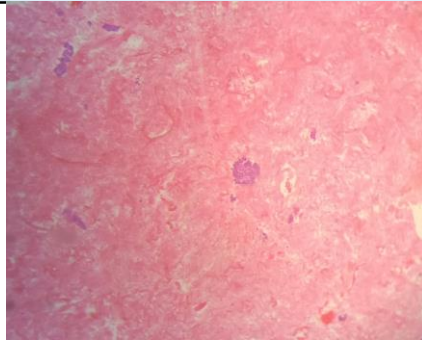

SPECIMEN

Product from uterus

GROSS

Received very scanty and tiny tissue piece.

Microscopy

Paucicellular Section examined shows RBCs with fibrin only.

Note : All biopsy specimen will be stored for 15 (fifteen) days, block and slides for 5 (five) years only from the time of receipt at the laboratory. No request ,for any of the above ,will be entertained after the due date.

Reference

- i) Rosai and Ackerman's Surgical Pathology.
- ii) Modern Surgical Pathology.

Gulshan Yadav, MD
Consultant Pathologist