

Patient Name	Ms. SUNIL 29466	Client Name	Pushpanjali Hospital	Specimen Received	22/04/19
Age/Sex	51 Years/Female	(Rewari)		Specimen Type	Tissue
Patient ID	011904220255	Client Code	MolQ1789CM	Collection Date	22/04/19
Specimen ID	MOLQ/B-703/19 (1)	Ref. Doctor	DR KIRAN	Report Date	26/04/19

SURGICAL PATHOLOGY REPORT

Cervix polyp

DIAGNOSIS

Endocervical polyp with chronic inflammation.

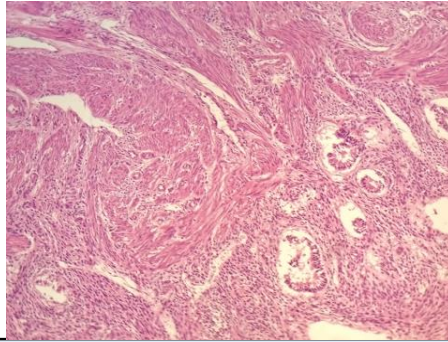

SPECIMEN

Cervix polyp

GROSS

Received multiple greyish white tissue piece.

Microscopy

Section examined shows endocervical glands and inflammatory cells. No granuloma and no malignant cells.

Note : All biopsy specimen will be stored for 15 (fifteen)days, block and slides for 5(five) years only from the time of receipt at the laboratory. No request ,for any of the above ,will be entertained after the due date.

Reference

- i) Rosai and Ackerman's Surgical Pathology.
- ii) Modern Surgical Pathology.

Gulshan Yadav, MD
Consultant Pathologist