

Patient Name	FIZA/AJAS	Client Name	Bandipora Collection	Specimen Received	21/04/19
Age/Sex	07 YRS/F		Centre, Jammu & Kashmir	Specimen Type	Tissue
Patient ID	011904180079	Client Code		Collection Date	21/04/19
Specimen ID	MOLQ/B-694/19	Ref. Doctor		Report Date	26/04/19

SURGICAL PATHOLOGY REPORT

Rectal polyp

DIAGNOSIS

Inflammatory polyp.

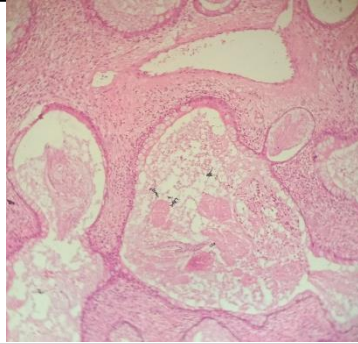

SPECIMEN

Rectal polyp

GROSS

Received 2.1x1.1cm greyish white tissue piece.

Microscopy

Section examined shows submucosal glands having cuboidal to columnar lining with small round nucleus surrounded by mononuclear inflammatory cells(lymphocyte, few polymorphs). No granuloma and no malignant cell seen.

Note : All biopsy specimen will be stored for 15 (fifteen)days, block and slides for 5(five) years only from the time of receipt at the laboratory. No request ,for any of the above ,will be entertained after the due date.

Reference

- i) Rosai and Ackerman's Surgical Pathology.
- ii) Modern Surgical Pathology.

Gulshan Yadav, MD
Consultant Pathologist