

Patient Name	Mr. MANZOOR AH	Client Name	Tantray Labs, Jammu &	Specimen Received	21/04/2019
Age/Sex	28 Years/Male	Kashmir		Specimen Type	Tissue
Patient ID	011904210369	Client Code	MolQ1849P	Collection Date	21/04/2019
Specimen ID	MOLQ/B-699/19			Report Date	25/04/2019

SURGICAL PATHOLOGY REPORT

Sebaceous cyst

DIAGNOSIS

Sebaceous cyst.

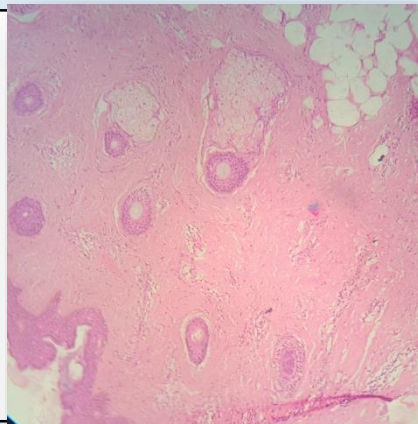

SPECIMEN

Sebaceous cyst

GROSS

Received 1x1cm greyish white tissue piece.

Microscopy

- Section examined shows Squamous lining epithelium having round to oval nucleus deeper tissue shows fibro collagenous cells and keratins flakes. No granuloma and no malignant cells.

Note : All biopsy specimen will be stored for 15 (fifteen)days, block and slides for 5(five) years only from the time of receipt at the laboratory. No request ,for any of the above ,will be entertained after the due date.

Reference

- Rosai and Ackerman's Surgical Pathology.
- Modern Surgical Pathology.

Gulshan Yadav, MD
Consultant Pathologist