

Patient Name	Mrs. HUSH ARA	Client Name	Civil Hospital-P	Specimen Received	21/04/19
Age/Sex	27 Years/Female	Client Code	MolQ1681P	Specimen Type	Tissue
Patient ID	011904200274	Ref. Doctor		Collection Date	21/04/19
Specimen ID	MOLQ/B-689/19			Report Date	23/04/19

SURGICAL PATHOLOGY REPORT

Left breast Fibroadenoma

DIAGNOSIS

FIBROADENOMA

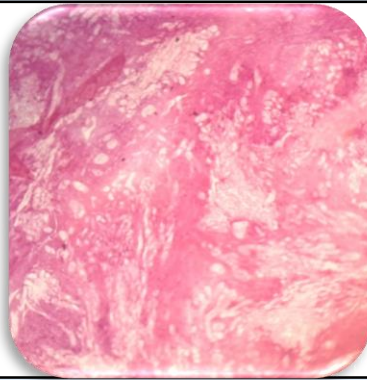

SPECIMEN

Left breast Fibroadenoma

GROSS

Received 3.5x2.9cm yellowish tissue piece well in capsulated.

Microscopy


Section examined shows ducts with cuboidal epithelium with small round nucleus surrounded by fibro collagenous tissue. No granuloma seen.

No malignant cells seen

Note : All biopsy specimen will be stored for 15 (fifteen)days, block and slides for 5(five) years only from the time of receipt at the laboratory. No request ,for any of the above ,will be entertained after the due date.

Reference

- i) Rosai and Ackerman's Surgical Pathology.
- ii) Modern Surgical Pathology.



**Gulshan Yadav, MD
Consultant Pathologist**