

Patient Name	Ms. YASMEENA KGNNAZ/BNL	Client Name	Tantray Labs,	Specimen Received	18/04/2019
Age/Sex	40Years/F		Jammu & Kashmir	Specimen Type	Tissue
Patient ID	011904190024	Client Code	MolQ1849P	Collection Date	18/04/2019
Specimen ID	MOLQ/B-681/19	Ref. Doctor		Report Date	22/04/2019

SURGICAL PATHOLOGY REPORT

Gall bladder

DIAGNOSIS

CHOLECYSTITIS AND CHOLELITHIASIS

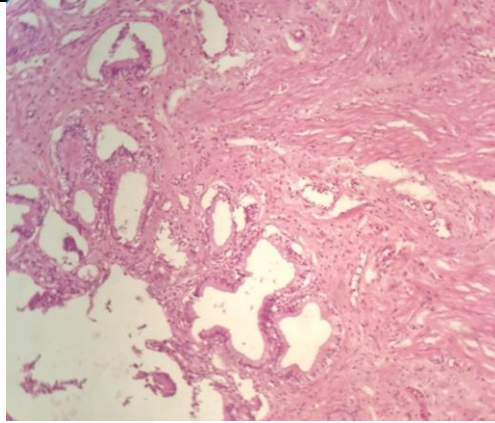

SPECIMEN

Gall bladder

GROSS

Received 6.5x2.3 cm long gall bladder. Cut section shows tiny stones.

Microscopy

1. Section examined shows ulcerative mucosa and Rokitansky-Aschoff sinuses (irregularly shaped tubular structures lined by cuboidal lining epithelium with round to oval nucleus) with fibrocollagenous tissue and inflammatory cells (lymphocytes).

Note : All biopsy specimen will be stored for 15 (fifteen) days, block and slides for 5 (five) years only from the time of receipt at the laboratory. No request, for any of the above, will be entertained after the due date.

Reference

- i) Rosai and Ackerman's Surgical Pathology.
- ii) Modern Surgical Pathology.

Gulshan Yadav, MD
Consultant Pathologist