

<b>Patient Name</b>	Mr. ME SHAFI KHAN	<b>Client Name</b>	Tantray Labs,	<b>Specimen Received</b>	16/04/2019
<b>Age/Sex</b>	40 Years/Male		Jammu & Kashmir	<b>Specimen Type</b>	Tissue
<b>Patient ID</b>	011904160054	<b>Client Code</b>	MolQ1849P	<b>Collection Date</b>	16/04/2019
<b>Specimen ID</b>	MOLQ/B-662/19	<b>Ref. Doctor</b>		<b>Report Date</b>	20/04/2019

## SURGICAL PATHOLOGY REPORT

left side neck

### DIAGNOSIS

**Lipoma**

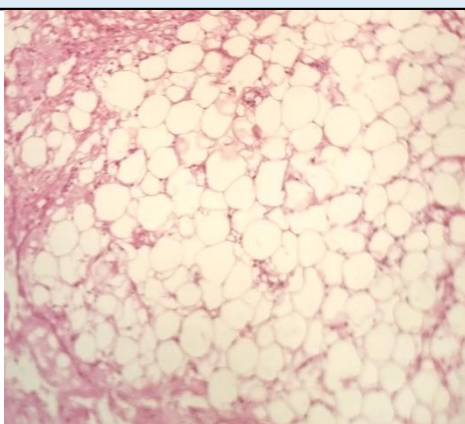

#### SPECIMEN

left side neck

#### GROSS

Received two greyish white tissue piece measuring 4x1.2,1.2x1.0cm.

#### Microscopy

1. Section examined shows mature adipose cells, fibrocollagenous tissue.
2. No granuloma and no malignant cells seen.

**Note :** All biopsy specimen will be stored for 15 (fifteen) days, block and slides for 5 (five) years only from the time of receipt at the laboratory. No request, for any of the above, will be entertained after the due date.

#### Reference

- i) Rosai and Ackerman's Surgical Pathology.
- ii) Modern Surgical Pathology. *Report generated at MolQ Laboratory, Gurgaon*

**Gulshan Yadav, MD**  
Consultant Pathologist