

Patient Name	Ms. MONA	Client Name	Civil Hospital Sec-10	Specimen Received	16/04/2019
Age/Sex	30 Years/Female	Client Code		Specimen Type	Tissue
Patient ID	011904160368	Ref. Doctor		Collection Date	16/04/2019
Specimen ID	MOLQ/B-659/19			Report Date	19/04/2019

SURGICAL PATHOLOGY REPORT

Ectopic pregnancy

DIAGNOSIS

Ectopic Pregnancy.

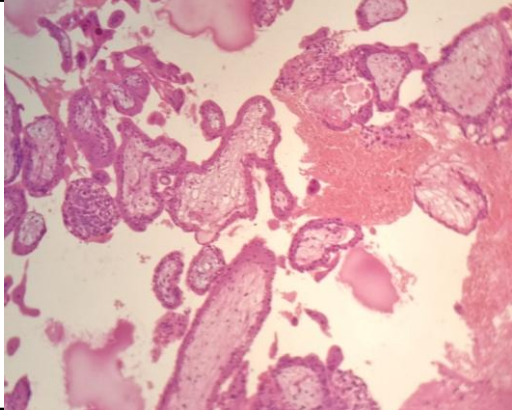

SPECIMEN
Ectopic pregnancy

GROSS
Received 5x2.5cm greyish white tissue piece cut section shows blood clot.

Microscopy

1. Section examined shows trophoblastic cells and blood clot, decidual cells.

Note : All biopsy specimen will be stored for 15 (fifteen)days, block and slides for 5(five) years only from the time of receipt at the laboratory. No request ,for any of the above ,will be entertained after the due date.

Reference

- i) Rosai and Ackerman's Surgical Pathology.
- ii) Modern Surgical Pathology. *Report generated at MolQ Laboratory, Gurgaon*

Gulshan Yadav, MD
Consultant Pathologist