

Patient Name	Mr. MANGERAM	Client Name	Khan Diagnostic Centre	Specimen Received	15/04/2019
Age/Sex	66 Years/Male	Client Code	MolQ1809CM	Specimen Type	Tissue
Patient ID	011904150347	Ref. Doctor		Collection Date	15/04/2019
Specimen ID	MOLQ/B-654/19			Report Date	19/04/2019

SURGICAL PATHOLOGY REPORT

Gastric biopsy

DIAGNOSIS

Non Specific Inflammation.

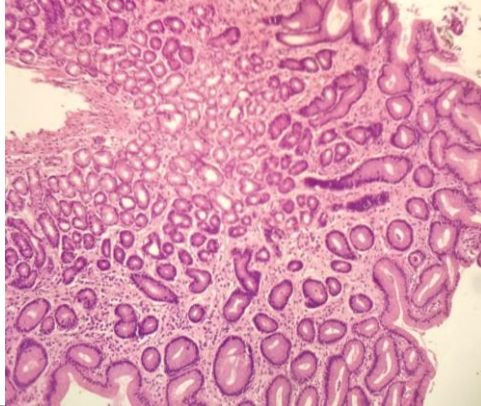

SPECIMEN

Gastric biopsy

GROSS

Received tiny greyish white tissue piece.

Microscopy

- Section examined shows mucosal lining epithelium with columnar cells, round to oval nucleus and Submucosal glands. No granuloma and no malignant cells seen.

Note : All biopsy specimen will be stored for 15 (fifteen)days, block and slides for 5(five) years only from the time of receipt at the laboratory. No request ,for any of the above ,will be entertained after the due date.

Reference

- Rosai and Ackerman's Surgical Pathology.
- Modern Surgical Pathology. *Report generated at MolQ Laboratory, Gurgaon*

Gulshan Yadav, MD
Consultant Pathologist