

Patient Name	BILKISS KGN	Client Name	Tantray Labs,	Specimen Received	12/04/2019
Age/Sex	35 Years/Female		Jammu & Kashmir	Specimen Type	Tissue
Patient ID	011904110123	Client Code	MolQ1849P	Collection Date	12/04/2019
Specimen ID	MOLQ/B-640/19	Ref. Doctor		Report Date	15/04/2019

SURGICAL PATHOLOGY REPORT

GALL BLADDER.

DIAGNOSIS

CHOLECYSTITIS WITH CHOLELITHIASIS

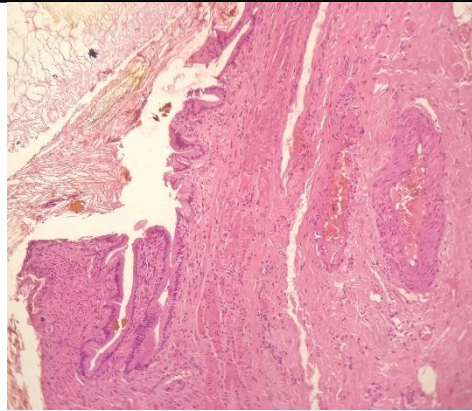

SPECIMEN

Gall Bladder.

GROSS

Received 6.5x2.8cm long gall with stones.

Microscopy

- Section examined shows ulcerative mucosa and Rokitansky-Aschoff sinuses (irregularly shaped tubular structures lined by cuboidal lining epithelium with round to oval nucleus) with fibro collagenous tissue and inflammatory cells (lymphocytes).

Note : All biopsy specimen will be stored for 15 (fifteen) days, block and slides for 5 (five) years only from the time of receipt at the laboratory. No request, for any of the above, will be entertained after the due date.

Reference

- Rosai and Ackerman's Surgical Pathology.
- Modern Surgical Pathology.

Gulshan Yadav, MD
Consultant Pathologist