

| | | | | | |
|---------------------|---------------|--------------------|-------------------------|--------------------------|------------|
| Patient Name | Mr. SANJAY | Client Name | Agarwal Pathology, Agra | Specimen Received | 09/04/2019 |
| Age/Sex | 30 YRS/M | Client Code | | Specimen Type | Tissue |
| Patient ID | 011904090004 | Ref. Doctor | | Collection Date | 09/04/2019 |
| Specimen ID | MOLQ/B-622/19 | | | Report Date | 16/04/2019 |

SURGICAL PATHOLOGY REPORT

Synovial tissue.

DIAGNOSIS

Non-Specific Inflammation.

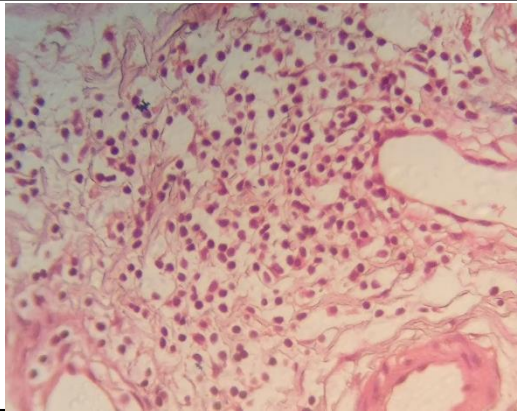

SPECIMEN

Synovial tissue.

GROSS

Received 3.5x2.5cm greyish white tissue piece.

Microscopy

1. Section examined shows fibro collagenous tissue, muscle bundles, mature adipose cells with blood vessels and few mononuclear inflammatory cells.
2. No granuloma and no malignant cells seen.

Note : All biopsy specimen will be stored for 15 (fifteen)days, block and slides for 5(five) years only from the time of receipt at the laboratory. No request ,for any of the above ,will be entertained after the due date.

Reference

- i) Rosai and Ackerman's Surgical Pathology.
- ii) Modern Surgical Pathology.

A handwritten signature in black ink, appearing to read 'Gulshan', written over a light blue rectangular background.

**Gulshan Yadav, MD
Consultant Pathologist**