

Patient Name	Mrs. PRIYANKA	Client Name	Lalita Memorial Hospital	Specimen Received	06/04/2019
Age/Sex	21 YRS/F		Pvt. Ltd. (Rewari)	Specimen Type	Tissue
Patient ID	011904060380	Client Code		Collection Date	06/04/2019
Specimen ID	MOLQ/B-611/19			Report Date	11/04/2019

SURGICAL PATHOLOGY REPORT

Product of conception.

DIAGNOSIS

Molar pregnancy

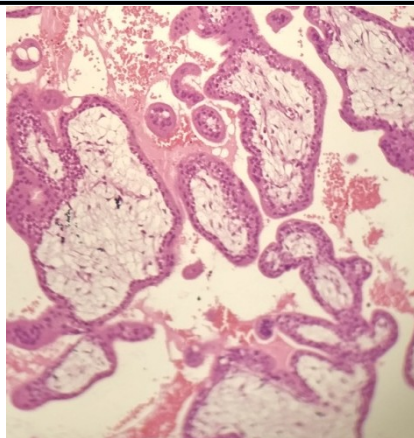

SPECIMEN

Product of conception.

GROSS

Received multiple greyish white tissue piece.

Microscopy

1. Section examined shows trophoblastic cells with few cells shows hydropic changes .

Note : All biopsy specimen will be stored for 15 (fifteen)days, block and slides for 5(five) years only from the time of receipt at the laboratory. No request ,for any of the above ,will be entertained after the due date.

Reference

- i) Rosai and Ackerman's Surgical Pathology.
- ii) Modern Surgical Pathology.

Gulshan Yadav, MD
Consultant Pathologist