

Patient Name	Mr. M TAHNAM 8391	Client Name	Patients Care ClinicalLaboratory	Specimen Received	06/04/2019
Age/Sex	Years/male		Jammu & Kashmir	Specimen Type	Tissue
Patient ID	011904050432	Client Code	MolQ1839P	Collection Date	06/04/2019
Specimen ID	MOLQ/B-608/19	Ref. Doctor	LIFE CARE DOORU	Report Date	10/04/2019

SURGICAL PATHOLOGY REPORT

Varicose vein

DIAGNOSIS

Varicose vein.

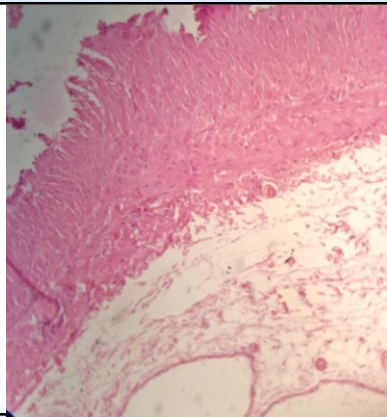

SPECIMEN

Varicose vein

GROSS

Received 4x2.1cm greyish white tissue piece.

Microscopy

Section examined shows dilated blood vessels containing RBCs surrounded by fibro collagenous tissue.

Note : All biopsy specimen will be stored for 15 (fifteen)days, block and slides for 5(five) years only from the time of receipt at the laboratory. No request ,for any of the above ,will be entertained after the due date.

Reference

- i) Rosai and Ackerman's Surgical Pathology.
- ii) Modern Surgical Pathology.

**Gulshan Yadav, MD
Consultant Pathologist**