

<b>Patient Name</b>	Mr. BIENDER	<b>Client Name</b>	Shri Balaji Multispeciality	<b>Specimen Received</b>	03/04/2019
<b>Age/Sex</b>	29 Years/Male		Hospital-Gurgaon	<b>Specimen Type</b>	Tissue
<b>Patient ID</b>	011904030162	<b>Client Code</b>	MolQ1269CM	<b>Collection Date</b>	03/04/2019
<b>Specimen ID</b>	MOLQ/B-587/19	<b>Ref. Doctor</b>		<b>Report Date</b>	08/04/2019

## SURGICAL PATHOLOGY REPORT

### Right gynecomastia

#### DIAGNOSIS

**Gynecomastia**

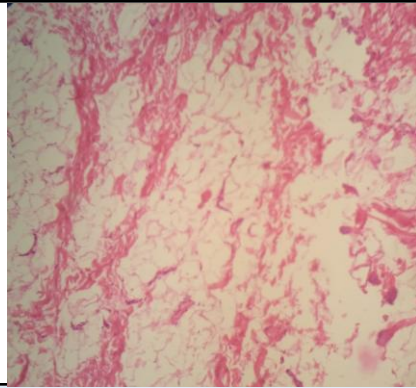

**SPECIMEN**  
Gynecomastia

**GROSS**  
Received 5x4.2cm greyish white tissue piece.

#### Microscopy

1. Section examined shows few ductal cells with mature adipose cells and blood vessels. No granuloma and no malignant cells seen.

**Note :** All biopsy specimen will be stored for 15 (fifteen)days, block and slides for 5(five) years only from the time of receipt at the laboratory. No request ,for any of the above ,will be entertained after the due date.

#### Reference

- i) Rosai and Ackerman's Surgical Pathology.
- ii) Modern Surgical Pathology.

  
**Gulshan Yadav, MD**  
Consultant Pathologist