

Patient Name	Mrs. SITA	Client Name	Health Care Diagnostic Centre,	Specimen Received	31/03/2019
Age/Sex	27 Years/Female		Agra	Specimen Type	Tissue
Patient ID	011903310032	Client Code		Collection Date	31/03/2019
Specimen ID	MOLQ/B-559/19	Ref. Doctor		Report Date	04/04/2019

SURGICAL PATHOLOGY REPORT

Product of conception.

DIAGNOSIS

Product of conception.

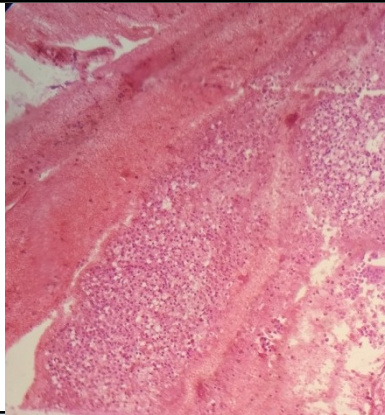

SPECIMEN

Product of conception.

GROSS

Received multiple greyish white tissue piece.

Microscopy

- Section examined shows trophoblastic cells, Decidual cells and blood clot. No hydropic changes seen.

Note : All biopsy specimen will be stored for 15 (fifteen)days, block and slides for 5(five) years only from the time of receipt at the laboratory. No request ,for any of the above ,will be entertained after the due date.

Reference

- Rosai and Ackerman's Surgical Pathology.
- Modern Surgical Pathology.

**Gulshan Yadav, MD
Consultant Pathologist**