

| | | | | | |
|---------------------|------------------------|--------------------|-------------------------------|--------------------------|------------|
| Patient Name | Ms. TAJA SALOOR | Client Name | Tantray Labs, Jammu & Kashmir | Specimen Received | 30/03/2019 |
| Age/Sex | 60 Years/Female | Client Code | MolQ1849P | Specimen Type | Tissue |
| Patient ID | 011903280524 | Ref. Doctor | WANI LABS | Collection Date | 30/03/2019 |
| Specimen ID | MOLQ/B-571/19 | | | Report Date | 04/04/2019 |

SURGICAL PATHOLOGY REPORT

Uterus

DIAGNOSIS

CHRONIC CERVICITIS

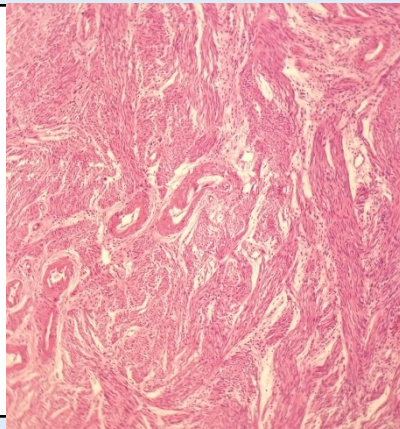

SPECIMEN

Uterus

GROSS

Received 6.3x4.5 cm uterus with cervix with bilateral adnexa, ovary measuring 1.5x1.5 cm, 1.5x1.5 cms.

Microscopy

Section examined shows

1. Endometrium with proliferative phase
2. Myometrium with Adenomyosis
3. Cervix with mononuclear inflammatory cells
4. Ovary and tube unremarkable
5. Other ovary and tube unremarkable

Note : All biopsy specimen will be stored for 15 (fifteen) days, block and slides for 5 (five) years only from the time of receipt at the laboratory. No request ,for any of the above ,will be entertained after the due date.

Reference

- i) Rosai and Ackerman's Surgical Pathology.
- ii) Modern Surgical Pathology.

A handwritten signature in black ink, appearing to read 'Gulshan', written over a light blue rectangular background.

**Gulshan Yadav, MD
Consultant Pathologist**