Patient Name	Ms. PAVITRA DEVI	Client Name	Lalita Memorial Hospital	Specimen Received	29/03/2019
Age/Sex	42Years/Female		Pvt. Ltd. (Rewari)	Specimen Type	Tissue
Patient ID	011903290400	Client Code	MolQ1652P	Collection Date	29/03/2019
Specimen ID	MOLQ/B-541/19	Ref. Doctor		Report Date	03/04/2019

SURGICAL PATHOLOGY REPORT

Cervical Polyp

DIAGNOSIS

ENDOCERVICAL POLYP

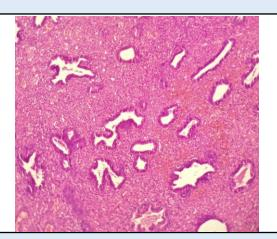

SPECIMEN

Cervical Polyp

GROSS

Received 2x1.5 cm greyish white tissue piece. Fibroid shows 3x2 cm.

Microscopy

- Section examined shows endometrial and endocervical glands with columnar lining epithelium with round to oval nucleus, fibrocollagenous tissue. Stroma shows mononuclear inflammatory cells.
- 2. No malignant cells and no granuloma seen.

Note: All biopsy specimen will be stored for 15 (fifteen)days, block and slides for 5(five) years only from the time of receipt at the laboratory. No request ,for any of the above ,will be entertained after the due date.

Reference

- i) Rosai and Ackerman's Surgical Pathology.
- ii) Modern Surgical Pathology. Report generated at MolQ Laboratory, Gurgaon

Gulshan Yadav, MD Consultant Pathologist