

Patient Name	Mr. FAREED AH 8268	Client Name	Patients Care Clinical	Specimen Received	30/03/2019
Age/Sex	25 Years/Male		Laboratory, J& K	Specimen Type	Tissue
Patient ID	011903300346	Client Code	MolQ1839P	Collection Date	30/03/2019
Specimen ID	MOLQ/B-552/19	Ref. Doctor	LIFE CARE CLI LAB	Report Date	02/04/2019

SURGICAL PATHOLOGY REPORT

Fistula in Anal Canal

DIAGNOSIS

NON-SPECIFIC INFLAMMATION

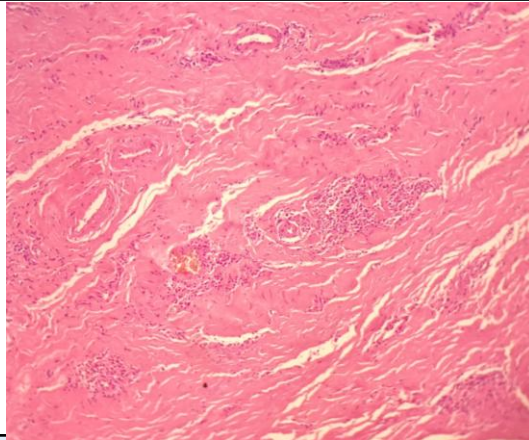

SPECIMEN

Fistula in Anal Canal

GROSS

Received 1.5x1.0 cm greyish white tissue piece.

Microscopy

Section examined shows fibrocollagenous tissue inflammatory cells (polymorphs, lymphocytes), blood vessels.

No malignant cells and no granuloma seen.

Note : All biopsy specimen will be stored for 15 (fifteen)days, block and slides for 5(five) years only from the time of receipt at the laboratory. No request ,for any of the above ,will be entertained after the due date.

Reference

- i) Rosai and Ackerman's Surgical Pathology.
- ii) Modern Surgical Pathology.

Gulshan Yadav, MD
Consultant Pathologist